

## Revista Portuguesa de **Cardiologia**

Portuguese Journal of **Cardiology** 

www.revportcardiol.org



IMAGE IN CARDIOLOGY

## Basal type 'broken heart' in a postpartum woman: Utility of speckle tracking echocardiography



Miocardiopatia de *stress* do tipo basal em puérpera: utilidade da ecocardiografia de *speckle tracking* 

Nikolaos Miaris<sup>a,\*</sup>, Nearchos Kasinos<sup>a</sup>, Archontoula Michelongona<sup>a</sup>, Afroditi Konstantara<sup>a</sup>, Dimitrios Barmpagiannis<sup>a</sup>, Antonios Destounis<sup>a</sup>, Panagiotis Zachos<sup>a</sup>, Evangelia Nyktari<sup>b</sup>, Anastasios Theodosis-Georgilas<sup>a</sup>, Dimitrios Beldekos<sup>a,†</sup>, Evangelos Pisimisis<sup>a</sup>

Received 17 April 2020; accepted 28 April 2020

A 34-year-old female with no cardiovascular history presented chest pain within two hours of a 38-week-gestation cesarean delivery. She was hemodynamically stable. Serum troponin I (2529.6 ng/l, cutoff 15.6 ng/l) and brain natriuretic peptide (508 pg/ml, cutoff 100 pg/ml) were elevated. Her electrocardiogram showed normal sinus rhythm (heart rate 50 bpm) without ischemic changes. Transthoracic echocardiography (TTE) revealed increased left ventricular (LV) dimensions, left ventricular ejection fraction (LVEF) 47%, global longitudinal strain (GLS) -19% with marked basal impairment, moderate central mitral regurgitation (MR) with apical displacement of the leaflet coaptation point, and normal right ventricular dimensions and function (Figure 1A,

E-mail address: nmiaris@gmail.com (N. Miaris).

Table 1 and Video 1). Invasive coronary angiography revealed no lesions (Figure 2), while myocarditis was precluded by the absence of infection and pericardial effusion and normal serum C-reactive protein levels.

One month later, repeat TTE revealed LV recovery (LVEF 63%, GLS -21% with apparent improvement in basal segments, trivial MR) (Figure 1B, Table 1 and Video 1). Meanwhile, cardiovascular magnetic resonance showed no late gadolinium enhancement and normal T2-weighted short tau inversion recovery imaging, while T1 and T2 mapping were consistent with low-grade edema at the basal septum where systolic dysfunction was noted in the acute setting (Figure 3). Indexed LV end-diastolic and end-systolic volumes were 110 ml/m² and 33 ml/m², respectively (LVEF 70%).

The physical and emotional stress associated with cesarean surgery, LV basal segment systolic impairment leading to basal ballooning and moderate functional MR (also enhanced by peripartum hemodynamic conditions) and the rapid recovery suggest basal Takotsubo cardiomyopathy.

a Cardiology Department, "Tzaneio" General Hospital of Piraeus, Piraeus, Greece

<sup>&</sup>lt;sup>b</sup> Bioiatriki Magnetic Resonance Unit, Athens, Greece

 $<sup>^{\</sup>ast}$  Corresponding author.

 $<sup>^\</sup>dagger\,$  Deceased. In memoriam of his dedication to cardiology, echocardiography and knowledge sharing.

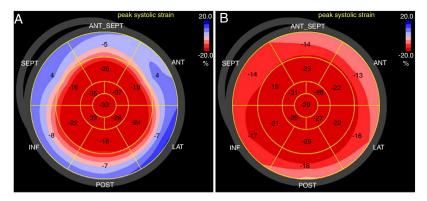

Figure 1 Transthoracic echocardiography. Bull's eye plot of left ventricular longitudinal strain showing (A) impaired values of basal walls in the acute phase and (B) their recovery one month later. ANT: anterior wall; ANT\_SEPT: anteroseptal wall; INF: inferior wall; LAT: lateral wall; POST: posterior wall; SEPT: septal wall.

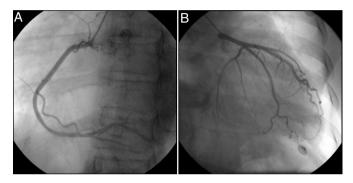

**Figure 2** Invasive coronary angiography revealing no lesions. (A) Left anterior oblique view of the right coronary artery; (B) right anterior oblique view of the left coronary artery.

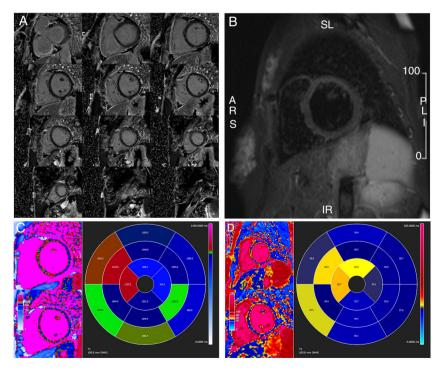

**Figure 3** Cardiovascular magnetic resonance one month after the acute phase. (A) Gadolinium study with no late enhancement; (B) T2-weighted short tau inversion recovery imaging showing no residual macroscopic myocardial inflammation or edema; (C) T1 mapping study and (D) T2 mapping study showing low-grade septal edema.

**Table 1** Transthoracic echocardiography findings indicating impaired basal left ventricular systolic function with basal ballooning in the acute phase and resolution of findings one month later.

TTE findings	Acute phase	One month later
LVEDD (mm)	56	47
LVESD (mm)	43	33
LVEF <sup>a</sup>	47%	63%
LV GLS	-19%	-21%
	Impairment of basal	
	segments	
MR	Moderate	Trivial
	Central jet direction,	
	apical displacement of	
	leaflet coaptation point	

GLS: global longitudinal strain; LV: left ventricular; LVEDD: left ventricular end-diastolic diameter; LVEF: left ventricular ejection fraction; LVESD: left ventricular end-systolic diameter; MR: mitral regurgitation; TTE: transthoracic echocardiography.

## **Conflicts of interest**

The authors have no conflicts of interest to declare.

## Appendix A. Supplementary material

Supplementary material associated with this article can be found in the online version at doi:10.1016/j.repc. 2020.04.010.

<sup>&</sup>lt;sup>a</sup> Measured by the modified Simpson's biplane rule using apical 4-chamber and 2-chamber views.