





IMAGE IN CARDIOLOGY

Caseous calcification of the mitral annulus in a cardiac arrest survivor



Calcificação caseosa do anel mitral num sobrevivente de paragem cardíaca

Alzira Nunes^{a,*}, Paulo Araújo^a, Sofia Torres^a, Carla Sousa^a, Mariana Vasconcelos^a, Maria Júlia Maciel^{a,b}

^a Serviço de Cardiologia, Centro Hospitalar Universitário de São João, E.P.E., Porto, Portugal ^b Faculdade de Medicina da Universidade do Porto, Porto, Portugal

Received 10 September 2019; accepted 19 September 2019

A 72-year-old hypertensive woman was investigated after a cardiac arrest in ventricular fibrillation. The electrocardiogram showed atrial fibrillation and ST-segment elevation in DII, DIII, aVF and V5-6, and emergent cardiac catheterization revealed no significant coronary artery disease. Peak highsensitivity troponin was 47 676 ng/l. The transthoracic echocardiogram (TTE) identified an oval-shaped, calcified and homogeneously hyperechogenic mass involving the

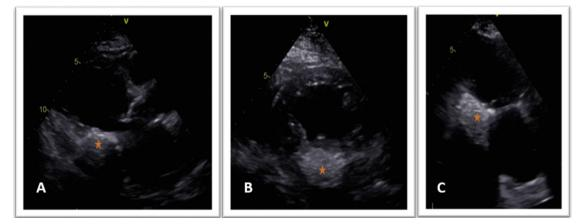

Figure 1 Two-dimensional transthoracic echocardiography: parasternal long-axis view (A), parasternal short-axis view (B) and apical 2-chamber view (C), revealing a hyperechogenic mass (star) at the base of the posterior leaflet with significant infiltration of the myocardium.

* Corresponding author.

E-mail address: zira.nunes.2@gmail.com (A. Nunes).

^{2174-2049/© 2020} Sociedade Portuguesa de Cardiologia. Published by Elsevier España, S.L.U. This is an open access article under the CC BY-NC-ND license (http://creativecommons.org/licenses/by-nc-nd/4.0/).

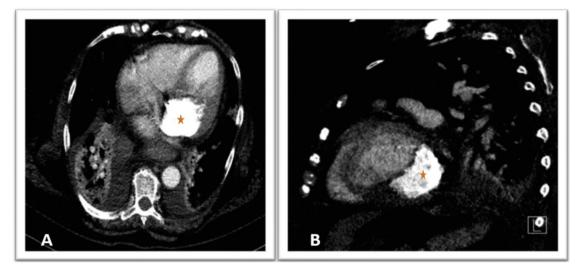

Figure 2 Computed tomography non-contrast acquisition images in axial (A) and sagittal (B) planes showing an elongated and grossly calcified mass in the mitral annulus (star) projecting into the left ventricular cavity.

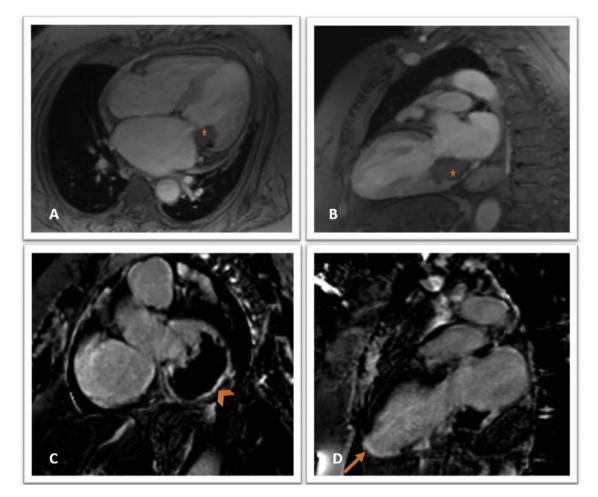

Figure 3 Cine gradient echo magnetic resonance imaging sequences in 4-chamber (A) and 2-chamber view (B), showing a hypointense mass (star) in the inferior and lateral region of the mitral annulus, extending to the inferior basal segment; delayed postcontrast images showing late enhancement at the periphery of the lesion (C, arrowhead) and transmural late enhancement in the inferior mid-apical and apex segments (D, arrow).

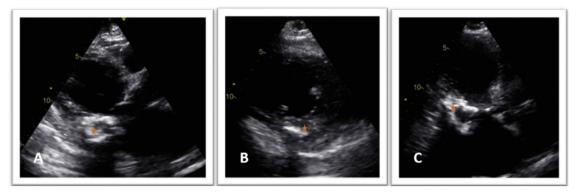

Figure 4 Two-dimensional transthoracic echocardiography, parasternal long-axis view (A), parasternal short-axis view (B) and apical 3-chamber view (C) revealing the calcified mass with hypoechoic areas (star).

mitral annulus and posterior leaflet, without significant valvular obstruction, and infiltrating the basal segments of the inferior, posterior and lateral walls (Figure 1); severe mitral regurgitation; and a non-dilated left ventricle with normal ejection fraction. Cardiac computed tomography (CT) confirmed the calcific nature of the mass (Figure 2). Further characterization with magnetic resonance imaging (MRI) (Figure 3) demonstrated a mass-like lesion measuring 50 mm×35 mm×45 mm, hypointense in T2-weighted and gradient echo sequences, with peripheral enhancement in postcontrast delayed series, compatible with caseous calcification. Transmural delayed enhancement was also noted in the apex and inferior mid-apical segments compatible with an embolic infarction. Given the features of the mass, it was considered unresectable and a conservative approach

was adopted. One month later, at the follow-up visit, TTE revealed hypoechoic areas, possibly due to a greater degree of liquefaction (Figure 4).

This case illustrates the complementary role of multimodality imaging in a challenging diagnosis of caseous necrosis of the mitral annulus, in a patient with a cardioembolic infarction. While TTE identified the presence of the mass and its functional significance, CT confirmed its calcified nature and MRI was essential for excluding other potential etiologies as well as to confirm the infarction scar.

Conflicts of interest

The authors have no conflicts of interest to declare.