

Revista Portuguesa de Cardiologia

Portuguese Journal of Cardiology

www.revportcardiol.org



CASE REPORT

Myocardial cleft in a patient with Takotsubo cardiomyopathy: An unusual association identified by cardiac magnetic resonance



Vânia Ribeiro^{a,*}, Teresa Pinho^a, Sílvia Marta Oliveira^a, António J. Madureira^b, Isabel Ramos^b, Maria Júlia Maciel^a

Received 5 July 2013; accepted 8 July 2013 Available online 14 February 2014

KEYWORDS

Myocardial cleft; Cardiovascular magnetic resonance; Takotsubo cardiomyopathy **Abstract** We present the case of an 84-year-old woman admitted for Takotsubo cardiomyopathy complicated by congestive heart failure. Cardiovascular magnetic resonance (CMR) imaging was performed on day five and confirmed severely depressed left ventricular systolic function with typical apical ballooning. In steady-state free precession long-axis cine imaging, a basal inferior myocardial cleft was also observed, with no signs of myocardial noncompaction or regional wall motion abnormalities involving this segment. The pre-discharge CMR study confirmed the presence of a basal inferior myocardial cleft and significant improvement in left ventricular systolic function.

Myocardial clefts are congenital abnormalities that have been described in healthy individuals as well as in the setting of hypertrophic cardiomyopathy, but it is not clear whether it is a benign structural variant or a distinct cardiomyopathy phenotype. To our knowledge this is the first reported case of this abnormality in a patient with Takotsubo cardiomyopathy.

© 2013 Sociedade Portuguesa de Cardiologia. Published by Elsevier España, S.L. All rights reserved.

PALAVRAS-CHAVE

Fenda miocárdica; Ressonância magnética cardíaca; Cardiomiopatiade Takotsubo Fenda miocárdica num doente com cardiomiopatia de Takotsubo: uma associação invulgar identificada na ressonância magnética cardíaca

Resumo Apresentamos o caso de uma mulher de 84 anos de idade admitida por cardiomiopatia de Takotsubo, complicada com insuficiência cardíaca. Realizou ressonância magnética cardíaca (RMC) ao quinto dia de internamento que confirmou a presença de disfunção sistólica grave do ventrículo esquerdo e imagem típica de balonamento apical. Foi também visualizada uma fenda

E-mail address: ribeiro_vania@hotmail.com (V. Ribeiro).

^a Cardiology Department, São João Hospital, Oporto Faculty of Medicine, Porto, Portugal

^b Radiology Department, São João Hospital, Oporto Faculty of Medicine, Porto, Portugal

^{*} Corresponding author.

111.e2 V. Ribeiro et al.

miocárdica no ventrículo esquerdo com localização ínfero-basal, sem sinais de não-compactação miocárdica associada ou alterações da motilidade envolvendo este segmento. A RMC pré-alta confirmou a presença da referida fenda miocárdica e uma melhoria significativa da função sistólica ventricular esquerda.

As fendas miocárdicas são anomalias congénitas que têm sido descritas em indivíduos saudáveis, assim como, no contexto da cardiomiopatia hipertrófica, não estando ainda esclarecido se será uma variante do normal ou um fenótipo associado a cardiomiopatia. Segundo o nosso conhecimento este é o primeiro caso descrito de uma fenda miocárdica num doente com cardiomiopatia de Takotsubo.

© 2013 Sociedade Portuguesa de Cardiologia. Publicado por Elsevier España, S.L. Todos os direitos reservados.

Case report

An 84-year-old overweight Caucasian woman, with arterial hypertension, presented to the emergency room with chest pain radiating to both arms and back. The patient denied any recent emotionally or physically stressful event. The admission ECG showed sinus rhythm, right bundle branch block, ST-segment elevation in the anterior leads (1 mm) and Q

waves in the inferior leads (Figure 1A). Due to suspicion of an acute anterior myocardial infarction, emergent coronary angiography was performed, which revealed no significant obstructive lesions (Figure 1B and C); ventriculography disclosed moderately to severely depressed left ventricular (LV) systolic function and marked apical ballooning with basal hyperkinesia (Figure 1D and E). A diagnosis of Takotsubo cardiomyopathy was presumed. The patient was admitted to

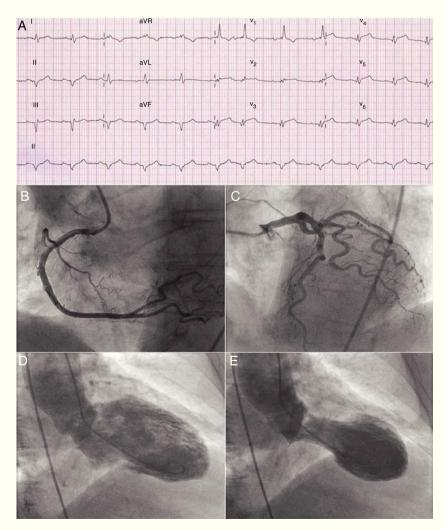

Figure 1 ECG showing ST-segment elevation in the anterior precordial leads (A); right coronary angiography (B) and left coronary angiography (C) without significant obstructive disease; left ventriculogram at end-diastole (D) and end-systole (E) showing basal hyperkinesia with apical ballooning.

the intensive cardiac care unit with congestive heart failure and was managed with diuretics, a beta-blocker, an angiotensin-converting enzyme inhibitor and anticoagulation with low molecular weight heparin. Laboratory data showed an increase in troponin I (peak 6.3 ng/ml) and brain natriuretic peptide (peak 2305 pg/ml). Cardiovascular magnetic resonance (CMR) imaging was performed on day five and confirmed severely depressed LV systolic function with mid-apical akinesia of the LV chamber. Unexpectedly, in steady-state free precession long-axis cine imaging, a basal inferior myocardial cleft was also observed (Figure 2). There were no signs of myocardial noncompaction or regional wall motion abnormalities involving this segment. After administration of gadolinium no myocardial delayed enhancement

was observed (Figure 3), which further substantiated the diagnosis of Takotsubo cardiomyopathy. The patient recovered and was discharged home on day 15, maintaining the same medical treatment. The pre-discharge CMR study confirmed the presence of a basal inferior myocardial cleft and recovery of LV systolic function (Figure 4).

Alterations in myocardial structure frequently overlooked in the past can nowadays become apparent with the increasing use of multislice computed tomography and CMR for evaluation of the coronary arteries and cardiac structures. LV clefts are recently reported structural abnormalities of the left ventricle discovered incidentally during cross-sectional diagnostic imaging procedures. They have been the focus of attention due to the possibility that they

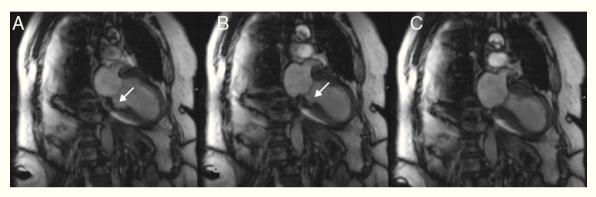

Figure 2 Left ventricular vertical long-axis steady-state free precession cardiac magnetic resonance cine images at end-diastole (A), mid-systole (B) and end-systole (C) demonstrates akinesia of the mid-apical segments of the left ventricle. A myocardial cleft (arrows) in the basal inferior segment was also observed, which was completely obliterated during end-systole.

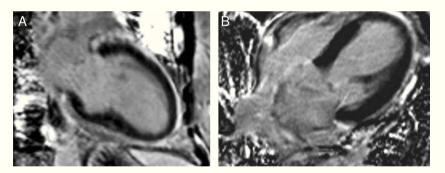

Figure 3 Left ventricular vertical (A) and horizontal (B) long-axis images revealing no myocardial delayed enhancement.

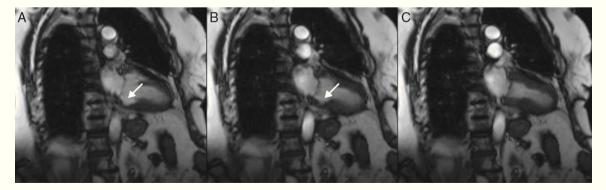

Figure 4 Pre-discharge end-diastole (A), mid-systole (B) and end-systole (C) left ventricular vertical long-axis steady-state free precession cardiac magnetic resonance cine images showing improvement in left ventricular systolic function and the myocardial cleft (arrows).

111.e4 V. Ribeiro et al.

are associated with hypertrophic cardiomyopathy (HCM), having been initially described in post-mortem hearts of patients with HCM1; later, in a study by Germans et al.2 among HCM mutation carriers, 81% had evidence of clefts. prompting the speculation that LV clefts might precede manifest hypertrophy. However, Johansson et al.³ reported that myocardial clefts in the LV basal inferior wall and the interventricular septum in CMR studies are not confined to HCM patients, but are also found in healthy individuals and are associated with other clinical entities including hypertension and congenital heart disease (although genetic analysis for HCM carrier mutations was not performed). They defined clefts as discrete V-shaped extensions of blood signal penetrating >50% of the thickness of adjoining compact myocardium in long-axis views, that tend to narrow or occlude in systole, without local hypokinesia or dvskinesia.

This congenital structural variant of the myocardium is thought to be a result of myocardial fiber disarray in typical regions of LV (commonly seen in the interventricular septum and LV inferior wall) and possibly due to focal fissuring between circularly oriented myocardial muscle fascicles.⁴

Although the majority of authors consider it probable that LV clefts have no prognostic significance,⁵ a prospective study to clarify the clinical importance of these structures would be helpful. To our knowledge this is the first reported case of this abnormality in a patient with Takotsubo cardiomyopathy.

Ethical disclosures

Protection of human and animal subjects. The authors declare that no experiments were performed on humans or animals for this study.

Confidentiality of data. The authors declare that they have followed the protocols of their work center on the publication of patient data and that all the patients included in the study received sufficient information and gave their written informed consent to participate in the study.

Right to privacy and informed consent. The authors have obtained the written informed consent of the patients or subjects mentioned in the article. The corresponding author is in possession of this document.

Conflicts of interest

The authors have no conflicts of interest to declare.

References

- 1. Wein M, Wolf-Puetz A, Nirhues R, et al. Multiple left ventricular inferoseptal clefts. Herz. 2011;36:438–43.
- Germans T, Wilde AA, Dijkmans PA, et al. Structural abnormalities of the inferoseptal left ventricular wall detected by cardiac magnetic resonance imaging in carriers of hypertrophic cardiomyopathy mutations. J Am Coll Cardiol. 2006;48: 2518–23.
- 3. Johansson B, Maceira AM, Babu-Narayan SV, et al. Clefts can be seen in the basal inferior wall of the left ventricle and the interventricular septum in healthy volunteers as well as patients by cardiovascular magnetic resonance. J Am Coll Cardiol. 2007;50:1294–5.
- 4. Erol C, Koplay M, Olcay A, et al. Congenital left ventricular wall abnormalities in adults detected by gated cardiac multidetector computed tomography: clefts, aneurysms, diverticula and terminology problems. Eur J Radiol. 2012;81:3276–81.
- Afonso L, Kottam A, Khetarpal V. Myocardial cleft, crypt, diverticulum, or aneurysm? Does it really matter? Clin Cardiol. 2009;32:E48-51.