

CASE REPORT

Revista Portuguesa de Cardiologia Portuguese Journal of Cardiology www.revportcardiol.org





dynamic left ventricular dyssynchrony in a patient with repeated episodes of acute pulmonary edema: Improvement with cardiac resynchronization therapy

Coexistence of dynamic mitral regurgitation and

Maria Salomé Carvalho*, Maria João Andrade, Carla Reis, João Brito, Marisa Trabulo, Miguel Mendes

Hospital de Santa Cruz, Centro Hospitalar Lisboa Ocidental, Lisboa, Portugal

Received 24 June 2013; accepted 28 June 2013 Available online 25 November 2013

KEYWORDS

Functional mitral regurgitation; Left ventricular dyssynchrony; Stress echocardiography; Cardiac resynchronization therapy

PALAVRAS-CHAVE

Regurgitação mitral funcional; Dissincronia ventricular esquerda; Ecocardiografia de *stress*; Terapêutica de ressincronização cardíaca **Abstract** A 69-year-old woman with idiopathic dilated cardiomyopathy and chronic heart failure experienced repeated hospital admissions for acute pulmonary edema with no recognizable precipitating factor. Worsening mitral regurgitation was triggered by exercise echocardiography and significant intraventricular dyssynchrony was elicited by low-dose dobutamine stress echocardiography. After cardiac resynchronization therapy she remained free of hospitalizations for 12 months. This case highlights the dynamic nature of both functional mitral regurgitation and left ventricular dyssynchrony and illustrates how in some patients stress echocardiography can help to clarify clinical scenarios and help with the challenging task of selecting patients who will benefit from cardiac resynchronization therapy.

 $\ensuremath{\mathbb{C}}$ 2013 Sociedade Portuguesa de Cardiologia. Published by Elsevier España, S.L. All rights reserved.

Coexistência de regurgitação mitral dinâmica e dissincronia ventricular esquerda dinâmica numa doente com episódios repetidos de edema pulmonar agudo: melhoria após terapêutica de ressincronização cardíaca

Resumo Doente do sexo feminino, 69 anos de idade, com miocardiopatia dilatada idiopática e insuficiência cardíaca, que teve múltiplos internamentos por edema agudo do pulmão sem causa precipitante aparente. A demonstração do agravamento da regurgitação mitral no ecocardiograma de esforço e o aparecimento de uma dissincronia intraventricular óbvia, para além de reserva contráctil, no eco de *stress* com dobutamina, foram decisivos para a orientação terapêutica. A doente foi submetida a terapêutica de ressincronização cardíaca e manteve-se sem hospitalizações durante 12 meses. Este caso realça o carácter dinâmico da regurgitação

* Corresponding author.

E-mail address: mariasalomecarvalho@gmail.com (M.S. Carvalho).

^{2174-2049/\$ -} see front matter © 2013 Sociedade Portuguesa de Cardiologia. Published by Elsevier España, S.L. All rights reserved. http://dx.doi.org/10.1016/j.repce.2013.06.029

mitral funcional e da dissincronia ventricular esquerda. Ilustra, ainda, como a ecocardiografia de *stress* pode ajudar, em alguns doentes, a esclarecer quadros clínicos e ajudar na difícil tarefa que é selecionar doentes que irão beneficiar da terapêutica de ressincronização cardíaca. © 2013 Sociedade Portuguesa de Cardiologia. Publicado por Elsevier España, S.L. Todos os direitos reservados.

Introduction

Readmission rates are extremely high in patients with chronic heart failure (CHF). Identification of the pathophysiologic mechanism implicated in the acute deterioration of compensated CHF is essential to target treatment accordingly and prevent further readmissions.¹ Functional mitral regurgitation (FMR) is, by nature, dynamic and its evaluation by echocardiography may require a stress evaluation, which can also expose latent mechanical dyssynchrony in failing hearts.^{2,3} Through these attributes, stress echocardiography can assist in clarifying puzzling clinical scenarios as well as in defining the therapeutic strategy for the individual patient with relapsing acute heart failure symptoms.

Case report

A 69-year-old woman with known idiopathic dilated cardiomyopathy and chronic heart failure (CHF) was admitted after an episode of decompensation presenting as acute pulmonary edema. Over the previous four years since the diagnosis was first established, she had been admitted on several occasions for decompensated heart failure for which known precipitating factors were identified: hypertensive crisis, paroxysmal atrial fibrillation and poor compliance with medication. In the three months preceding the current admission, she experienced four successive episodes of pulmonary edema, all with no recognizable precipitating factor.

Her medical history revealed a long history of treated hypertension and dyslipidemia, and she had been followed in NYHA class II, under optimal medical therapy including beta-blockers, ACE inhibitors, furosemide, spironolactone, nitrates and warfarin, in addition to amiodarone and a statin. Eighteen months before the current admission, she received an implantable cardioverter-defibrillator (ICD) for primary prevention. Left ventricular ejection fraction was 30%.

Her ECG showed sinus rhythm with an intraventricular conduction delay (QRS duration 143 ms) with no obvious left bundle branch block (Figure 1). The echocardiogram showed a spherical dilated left ventricle with 32% ejection fraction (sphericity index 0.83; end-diastolic volume 117 ml; end-systolic volume 79 ml) and a moderately dilated left atrium (indexed end-systolic volume 37 ml/m²). The left ventricular filling pattern was consistent with delayed relaxation (E/A <1) and an E/e' ratio of 12. The mitral valve presented a tenting pattern, causing mild regurgitation at rest; effective regurgitant orifice area (EROA) was 9 mm² and regurgitant

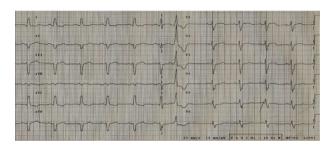

Figure 1 Electrocardiogram: sinus rhythm, intraventricular conduction delay (QRS duration 143 ms) and no obvious left bundle branch block.

volume (RV) was 13 ml by the PISA method. Atrioventricular dyssynchrony was absent, but there was interventricular dyssynchrony, with (Q-Ao) - (Q-Pulm) = 62 ms, and borderline intraventricular dyssynchrony (130 ms delay between septal and posterior walls by two-dimensional speckle tracking radial strain), with a faint septal flash. After clinical stabilization, a symptom-limited bicycle stress test was performed under full therapy on an echo tilt table. The patient exercised for six minutes at a low workload (20-50 W), interrupted due to severe dyspnea. Her blood pressure rose from 120/67 mmHg to 160/84 mmHg and her heart rate from 68 to 96 beats per minute. No left ventricular segmental dyssynergies, arrhythmias or ST-segment changes were induced. Nevertheless, an obvious increase in mitral regurgitation during exercise was observed, with an increase of 15 mm² (from 9 to 24 mm²) in EROA and an increase of 23 ml (from 13 to 36 ml) in RV (Figure 2). However, this worsening was not considered sufficient to justify surgical correction, especially in view of several echocardiographic morphological parameters predicting unsuccessful repair. Furthermore, the indication for cardiac resynchronization therapy (CRT) was questionable, given the non-LBBB QRS morphology and the QRS duration of <150 ms.

Taking all this into account, we decided to pursue our investigation through a low-dose dobutamine stress echo $(5-20 \ \mu g/kg/min)$. At peak dobutamine dose, intraventricular dyssynchrony became evident with an obvious septal flash, despite an improvement in global contractility, attesting the presence of contractile reserve. At this point, the resynchronization option seemed the most appropriate and the patient's ICD was upgraded to a cardiac resynchronization therapy device with defibrillator function. Three months later echocardiography showed no significant change in LV volume, ejection fraction, or mitral regurgitation at rest, but there was a clear improvement in cardiac output (from 2.9 to 4.6 l/min) and in ventricular synchronicity

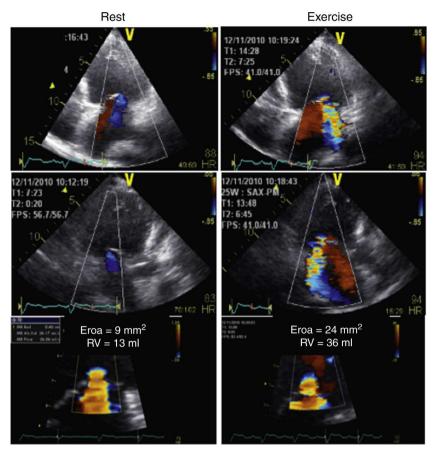

Figure 2 Color flow Doppler echocardiogram and flow convergence proximal to the effective regurgitant orifice at rest (left) and at peak exercise (right). The left panel demonstrates mild functional mitral regurgitation while the right panel shows the increase in mitral regurgitation following exercise, becoming moderate.

(Figure 3). The patient remained free of hospitalizations for 12 months.

Discussion and Conclusion

In patients with CHF readmitted for acute decompensation, efforts should be made to identify correctable causes or precipitating factors, as well as to ensure an optimal volume status and a tailored and titrated oral pharmacological regimen prior to discharge. However, in our patient, compliance with this approach and a close follow-up failed to prevent consecutive early readmissions, even on the day of discharge. Accordingly, we felt that something more had to be done.

Functional mitral regurgitation (FMR) is common in patients with CHF and LV dysfunction, regardless of etiology. FMR results from an imbalance between closing and opening forces on the mitral leaflets and has a negative impact on both symptoms and prognosis.^{4,5} In clinical practice, echocardiography is usually performed at rest. Several investigators have described dynamic changes in FMR, mainly exercise-induced, in patients with LV dysfunction. In patients with ischemic dilated cardiomyopathy and recent acute pulmonary edema, Piérard et al. showed that, unlike in patients in a control group, regurgitant volume doubled during exercise Doppler echocardiography, with increasing pulmonary pressures and limiting dyspnea.⁶ Exercise-induced changes in the severity of FMR in ischemic patients have been related to indices of valve deformation, but not to induction of myocardial ischemia.⁷ Also in non-ischemic patients, a significant increase in mitral valve EROA may be associated with dynamic LV dyssynchrony unmasked by exercise, as shown by D'Andrea et al. in a series of 60 patients with idiopathic dilated cardiomyopathy and narrow QRS duration undergoing supine bicycle exercise echocardiography.⁸ Moreover, several authors have reported the prognostic value of exercise-induced changes in severity of mitral regurgitation.^{9,10}

In our patient, we were able to demonstrate not only a substantial increase in mitral valve EROA and RV during exercise, but also an increase in LV dyssynchrony induced by low-dose dobutamine stress echocardiography. The coexistence of dynamic mitral regurgitation and dynamic left ventricular dyssynchrony has been reported in more than one-third of patients with chronic systolic LV dysfunction and is strongly correlated with changes in stroke volume during exercise, causing symptoms out of proportion to LV dysfunction and resting MR.^{11,12}

How best to select patients who will benefit from CRT is still a matter of debate. A significant lack of consistency between QRS duration and CRT response is recognized. Several recent observational studies have underlined the association between FMR and LV electromechanical delay in

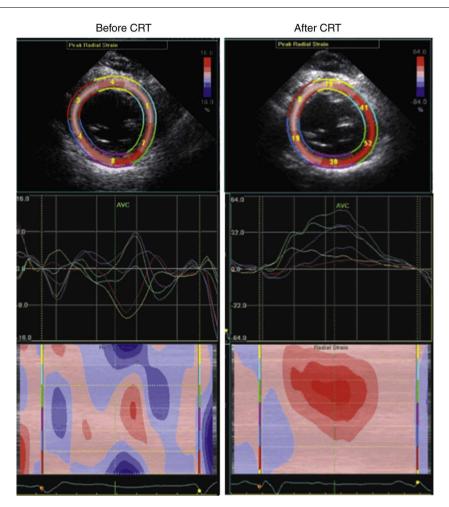

Figure 3 Speckle tracking radial strain analysis (left) before and (right) after cardiac resynchronization therapy (CRT): a significant decrease in LV dyssynchrony is seen after CRT.

dilated patients with prolonged QRS.¹³ Moreover, patients showing contractile reserve with dobutamine have a favorable clinical and reverse remodeling response to CRT.¹⁴⁻¹⁶

This case confirms that both FMR and LV synchronicity have a dynamic component. It also supports the concept that exercise is the preferred stressor for the assessment of dynamic mitral regurgitation, while both exercise and dobutamine can be used in the assessment of LV dyssynchrony. Finally, it highlights the role of stress echocardiography for clarifying unforeseen clinical scenarios as well as helping to carry out the challenging task of selecting CRT candidates.

Ethical disclosures

Protection of human and animal subjects. The authors declare that no experiments were performed on humans or animals for this study.

Confidentiality of data. The authors declare that they have followed the protocols of their work center on the publication of patient data and that all the patients included in the study received sufficient information and gave their written informed consent to participate in the study.

Right to privacy and informed consent. The authors declare that no patient data appear in this article.

Conflicts of interest

The authors have no conflicts of interest to declare.

References

- 1. Metra M, Felker GM, Zacà V, et al. Acute heart failure: multiple clinical profiles and mechanisms require tailored therapy. Int J Cardiol. 2010;144(2):175–9.
- 2. Lancellotti P, Magne J. Stress testing for the evaluation of patients with mitral regurgitation. Curr Opin Cardiol. 2012;27(5):492-8.
- 3. Piérard LA. Left ventricular dyssynchrony and functional mitral regurgitation: two dynamic conditions. Eur Heart J. 2007;28:924-5.
- 4. Lancellotti P, Moura L, Pierard LA, et al. European Association of Echocardiography recommendations for the assessment of valvular regurgitation. Part 2: Mitral and tricuspid regurgitation (native valve disease). Eur J Echo. 2010;11: 307-22.
- 5. Bajraktari G, Emini M, Shabani X, et al. Predictors of mortality in medically treated patients with congestive heart failure of

non-rheumatic etiology and reduced systolic function. Eur J Intern Med. 2009;20(4):362–5.

- Piérard LA, Lancellotti P. The role of ischemic mitral regurgitation in the pathogenesis of acute pulmonary edema. N Engl J Med. 2004;351:1627–34.
- Lancellotti P, Lebrun F, Piérard LA. Determinants of exerciseinduced changes in mitral regurgitation in patients with coronary artery disease and left ventricular dysfunction. J Am Coll Cardiol. 2003;42:1921–8.
- D'Andrea A, Caso P, Cuomo S, et al. Effect of dynamic myocardial dyssynchrony on mitral regurgitation during supine bicycle exercise stress echocardiography in patients with idiopathic dilated cardiomyopathy and 'narrow' QRS. Eur Heart J. 2007;28:1004–11.
- 9. Lancellotti P, Gerard PL, Pierard LA. Long-term outcome of patients with heart failure and dynamic functional mitral regurgitation. Eur Heart J. 2005;26:1528–832.
- Peteiro J, Monserrat L, Piñón P, et al. Value of resting and exercise mitral regurgitation during exercise echocardiography to predict outcome in patients with left ventricular dysfunction. Rev Esp Cardiol. 2007;60(3):234–43.

- Lafitte S, Bordachar P, Lafitte M, et al. Dynamic ventricular dyssynchrony: an exercise-echocardiography study. J Am Coll Cardiol. 2006;47:2253–9.
- Lancellotti P, Stainier PY, Lebois F, et al. Effect of dynamic left ventricular dyssynchrony on dynamic mitral regurgitation in patients with heart failure due to coronary artery disease. Am J Cardiol. 2005;96:1304–7.
- Ennezat PV, Gal B, Kouakam C, et al. Cardiac resynchronisation therapy reduces functional mitral regurgitation during dynamic exercise in patients with chronic heart failure: an acute echocardiographic study. Heart. 2006;92(8): 1091–5.
- Moonen M, O'Connor K, Magne J, et al. Stress echocardiography for selecting potential responders to cardiac resynchronisation therapy. Heart. 2010;96:1142–6.
- Ciampi Q, Pratali L, Citro R, et al. Identification of responders to cardiac resynchronization therapy by contractile reserve during stress echocardiography. Eur J Heart Fail. 2009;11:489–96.
- Parsai C, Baltabaeva A, Anderson L, et al. Low-dose dobutamine stress echo to quantify the degree of remodelling after cardiac resynchronization therapy. Eur Heart J. 2009;30:950–8.