

Revista Portuguesa de Cardiologia Portuguese Journal of Cardiology www.revportcardiol.org

IMAGE IN CARDIOLOGY

Cardiac magnetic resonance imaging: A non-invasive tool for the diagnosis of eosinophilic myocarditis





Ressonância magnética cardíaca: a ferramenta não invasiva, para o diagnóstico de miocardite eosinofílica

María Martín^{a,*}, Ana García-Campos^a, Cecilia Corros^a, José Rozado^a, Santiago Colunga^a, María Luisa Rodríguez^a, Jesús de la Hera^a, José Sergio Hevia^a, Elena Santamarta^b

^a Department of Cardiology, Hospital Universitario Central de Asturias, Oviedo, Spain ^b Department of Radiology, Hospital Universitario Central de Asturias, Oviedo, Spain

Received 19 May 2013; accepted 25 June 2013 Available online 25 November 2013

Acute eosinophilic myocarditis is a rare disorder characterized by diffuse or focal myocardial inflammation with eosinophilic infiltration. Early treatment can reduce its mortality. Here we report the case of a 64-year-old-man with a previous history of asthma and chronic eosinophilic pneumonia who was admitted to the cardiology department complaining of atypical chest pain and flu-like illness for two days. The ECG showed negative T waves in leads V4-V6. Ultrasensitive troponin T was 1048 ng/l (normal range <14 ng/l) with C-reactive protein 2.1 mg/dl (normal 0-0.5 mg/dl) and increased eosinophil count of 21%. The echocardiogram demonstrated slightly increased left ventricular apical wall thickness (Figure 1A, arrow) and apical hypokinesia with borderline ejection fraction. Given the suspicion of eosinophilic vasculitis, intensive treatment with corticosteroids and immunosuppressive agents was begun.

A new echocardiogram nine days after admission showed a slight decrease in the thickness of the apical segment with normal ejection fraction (Figure1B, arrow). Cardiac

* Corresponding author.

magnetic resonance imaging (MRI) five days after admission showed elevated T2 signal intensity in the septo-apical and apical segments corresponding to tissue edema (Figure 1C, arrow) with delayed subendocardial hyperenhancement in the same segments (Figure 1D, arrow).

The presumptive diagnosis based on clinical, laboratory and imaging findings was eosinophilic myocarditis. After initiation of steroid and inmunosupressive therapy there was progressive clinical and laboratory improvement with resolution of the peripheral eosinophilia. A final diagnosis of eosinophilic myocarditis was made. Cardiac MRI is now a valuable tool, avoiding myocardial biopsy.

Ethical disclosures

Protection of human and animal subjects. The authors declare that no experiments were performed on humans or animals for this study.

Confidentiality of data. The authors declare that they have followed the protocols of their work center on the publication of patient data and that all the patients included in the

E-mail address: mmartinf7@hotmail.com (M. Martín).

^{2174-2049/\$ -} see front matter © 2013 Sociedade Portuguesa de Cardiologia. Published by Elsevier España, S.L. All rights reserved. http://dx.doi.org/10.1016/j.repce.2013.06.028

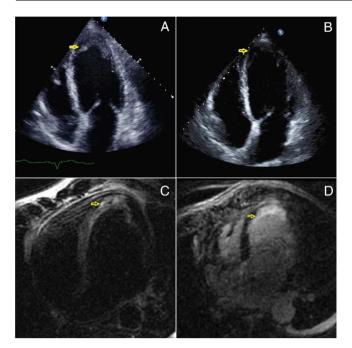

Figure 1 A) 2D echocardiogram showing slight increased of the apical wall thickness (arrow). B) 2D echocardiogram after treatment showing a decreased in the apical wall thickness (arrow). Cardiac MRI showing an elevated T2 signal intensity in the septo apical and apical segments corresponding to tissue edema (C) with delayed subendocardial enhancement in the same segments (D).

study received sufficient information and gave their written informed consent to participate in the study.

Right to privacy and informed consent. The authors declare that no patient data appear in this article.

Conflicts of interest

The authors have no conflicts of interest to declare.