

# Revista Portuguesa de Cardiologia Portuguese Journal of Cardiology www.revportcardiol.org



### IMAGE IN CARDIOLOGY

## Usefulness of cardiac computed tomography in planning and evaluating alcohol septal ablation\*

Utilidade da tomografia computorizada cardíaca no planeamento e avaliação do resultado da ablação septal por álcool

Ana Faustino<sup>a,\*</sup>, Nuno Ferreira<sup>b</sup>, Nuno Bettencourt<sup>b</sup>, Mónica Carvalho<sup>b</sup>, Daniel Leite<sup>b</sup>, Vasco Gama<sup>b</sup>

Received 26 June 2012; accepted 12 July 2012 Available online 16 February 2013

Alcohol septal ablation (ASA) is an option in the treatment of obstructive hypertrophic cardiomyopathy refractory to medical therapy.<sup>1-3</sup> Cardiac computed tomography (CT) is useful in the selection of patients, as it can simultaneously

assess the coronary anatomy and its spatial relations with the myocardium, which is essential in determining the feasibility of ASA and selecting the appropriate septal artery. It can also evaluate the success of the procedure, by assessing

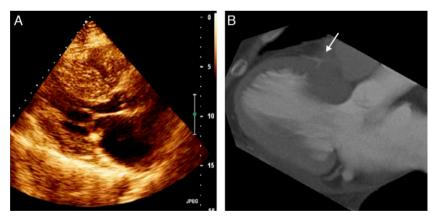

Figure 1 (A): Two-dimensional transthoracic echocardiogram in parasternal long-axis view in diastole; (B): the same view by multiplanar reconstruction (MPR) cardiac CT, 12 mm thickness, in diastole.

<sup>&</sup>lt;sup>a</sup> Serviço de Cardiologia, Centro Hospitalar e Universitário de Coimbra, Coimbra, Portugal

<sup>&</sup>lt;sup>b</sup> Serviço de Cardiologia, Centro Hospitalar de Vila Nova de Gaia/Espinho, Gaia, Portugal

<sup>\*</sup> Please cite this article as: Faustino, A; Utilidade da tomografia computorizada cardíaca no planeamento e avaliação do resultado da ablação septal por álcool. Rev Port Cardiol 2013. http://dx.doi.org/10.1016/j.repc.2012.07.009

<sup>\*</sup> Corresponding author.

E-mail address: anacatarina.faustino@gmail.com (A. Faustino).

A. Faustino et al.

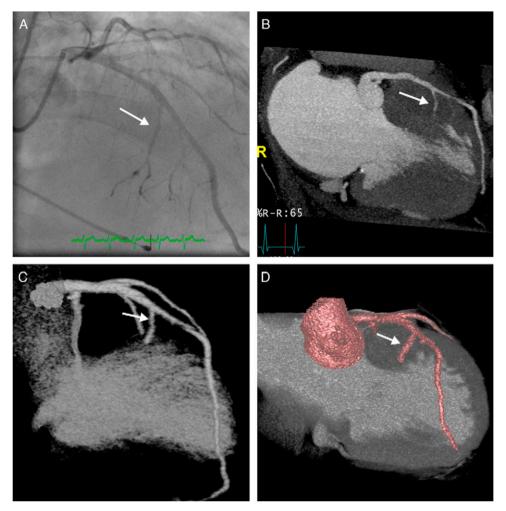

Figure 2 (A): Invasive coronary angiography in right anterior oblique view; (B): maximum intensity projection (MIP) CT coronary angiography, 12 mm thickness; (C) and (D): CT coronary angiography, three-dimensional reconstruction.

the obstruction decreasing and the extent of fibrotic tissue (without additional contrast if performed immediately following ASA), at low dose radiation exposure.<sup>1-3</sup>

The authors present images illustrating the value of CT, comparing it with the other imaging modalities normally used in this context.

Figure 1 compares images of left ventricular outflow tract (LVOT) obstruction by echocardiography (A) and CT (B), the latter also identifying a septal artery (arrow).

Figure 2 shows the anatomy of the septal arteries by invasive coronary angiography (A) and CT (B-D), showing the relationship between the septal arteries (arrow) and the

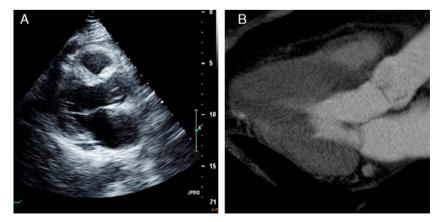

Figure 3 (A): Two-dimensional transthoracic echocardiogram in parasternal long-axis view in systole; (B): cardiac CT (MPR), 12 mm thickness, 3-chamber view, in systole (25% of the cardiac cycle).

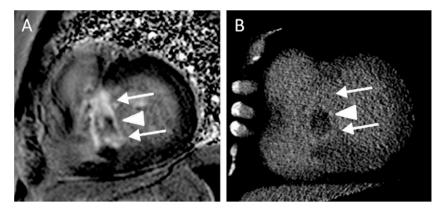

Figure 4 (A): Cardiac magnetic resonance (phase-sensitive inversion recovery), late enhancement study in short-axis view; (B): cardiac CT (MPR), 12 mm thickness, in the same view.

ventricular chamber (C) and the hypertrophied myocardium (B and D).

Images of the LVOT (Figure 3) by echocardiography (A) and CT (B) following ASA confirm the success of the procedure.

Figure 4 compares late enhancement images by magnetic resonance imaging (A) and CT (B) following ASA, showing areas of myocardial fibrosis (arrows) and microvascular lesion induced by alcohol ablation (triangle).

Cardiac CT is a non-invasive technique that can be used to plan ASA, assess the outcome and predict its long-term success.

#### Ethical disclosures

**Protection of human and animal subjects.** The authors declare that no experiments were performed on humans or animals for this study.

Confidentiality of data. The authors declare that they have followed the protocols of their work center on the publication of patient data and that all the patients included in the study received sufficient information and gave their written informed consent to participate in the study.

**Right to privacy and informed consent.** The authors declare that no patient data appear in this article.

#### Conflicts of interest

The authors have no conflicts of interest to declare.

#### References

- 1. Deux JF, Potet J, Lim P, et al. Is multidetector computed tomography a suitable alternative to MR imaging for the assessment of myocardial necrosis after alcohol septal ablation. Int J Cardiol. 2011, http://dx.doi.org/10.1016/j.ijcard.2011.07.015.
- Mitsutake R, Miura S, Sako H, et al. Usefulness of multidetector row computed tomography for the management of percutaneous transluminal septal myocardial ablation in patient with hypertrophic obstructive cardiomyopathy. Int J Cardiol. 2008;129:e61-3.
- Okayama S, Uemura S, Soeda T, et al. Role of cardiac computed tomography in planning and evaluating percutaneous transluminal septal myocardial ablation for hypertrophic obstructive cardiomyopathy. J Cardiovasc Comput Tomogr. 2010;4: 62-5.