

# Revista Portuguesa de **Cardiologia**Portuguese Journal of Cardiology www.revportcardiol.org



# IMAGE IN CARDIOLOGY

# Partial anomalous pulmonary venous return\*

# Retorno venoso pulmonar anómalo parcial

Ana Rita Almeida<sup>a,\*</sup>, Luís Lopes<sup>a</sup>, João Palas<sup>b</sup>, Rui Lopes<sup>b</sup>, Cecília Bagulho<sup>b</sup>, Hélder Pereira<sup>a</sup>

Received 6 May 2012; accepted 27 May 2012 Available online 23 December 2012

A 51-year-old man with no cardiovascular symptoms was referred for cardiac magnetic resonance imaging (CMRI) for further investigation of alterations observed on previous exams

CMRI revealed biventricular dilatation and paradoxical septal motion compatible with volume overload. Balanced steady-state free precession sequences in axial planes showed an anomalous vein oriented vertically and lateral to the aortic arch, communicating with the innominate vein (Figure 1), and a normal-sized coronary sinus.

Three-dimensional angiographic reconstruction of the heart and great vessels showed an anomalous pulmonary vein draining into the innominate vein (Figures 2 and 3), causing partial anomalous pulmonary venous return (PAPVR) from the left upper pulmonary lobe (Qp:Qs of 1.4:1).

PAPVR is a venous anomaly in which some pulmonary veins drain into the right atrium, directly or indirectly through a systemic vein. It has an overall incidence of 0.5% and most frequently involves the right lung. Anomalous left pulmonary veins generally drain the upper lobe into the innominate vein. PAPVR causes a left-to-right shunt that is usually insignificant and asymptomatic.

Figure 1 (A) Axial view, balanced steady-state free precession. Blue arrow – superior vena cava; yellow arrow – innominate vein; white arrow – anomalous vertical pulmonary vein. (B) Axial view, balanced steady-state free precession. Blue arrow – superior vena cava; red arrow – aortic arch; white arrow – anomalous vertical pulmonary vein.

E-mail address: anaalmeida31@gmail.com (A.R. Almeida).

<sup>&</sup>lt;sup>a</sup> Serviço de Cardiologia, Hospital Garcia de Orta, Almada, Portugal

<sup>&</sup>lt;sup>b</sup> Serviço de Radiologia, Hospital Garcia de Orta, Almada, Portugal

B

<sup>†</sup> Please cite this article as: Almeida AR. Retorno venoso pulmonar anómalo parcial. Rev Port Cardiol. 2012. doi:10.1016/j.repc.2012.05.015.

<sup>\*</sup> Corresponding author.

68 A.R. Almeida et al.

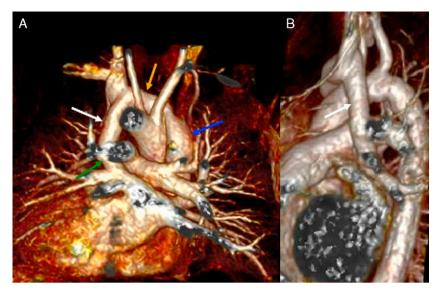

Figure 2 (A) Three-dimensional angiographic reconstruction: posterior view of the heart and great vessels. Green arrow – left pulmonary veins; white arrow – anomalous vertical pulmonary vein; yellow arrow – innominate vein; blue arrow – superior vena cava; (B) three-dimensional angiographic reconstruction: left lateral view of the heart and great vessels. White arrow – anomalous vertical pulmonary vein.

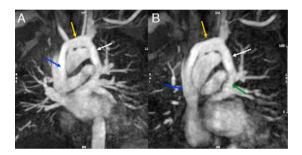

**Figure 3** (A and B) Multiplanar angiographic reconstruction. Blue arrow – superior vena cava; yellow arrow – innominate vein; white arrow – anomalous vertical pulmonary vein; green arrow – left pulmonary veins.

Diagnosis of PAPVR should be followed by screening for other congenital defects and assessment of its functional impact, for which CMRI is particularly useful. This anomaly may have a similar appearance to persistent left superior vena cava, and it is important to distinguish between the two.

# Ethical disclosures

**Protection of human and animal subjects.** The authors declare that no experiments were performed on humans or animals for this study.

**Confidentiality of data.** The authors declare that no patient data appear in this article.

**Right to privacy and informed consent.** The authors declare that no patient data appear in this article.

# Conflicts of interest

The authors have no conflicts of interest to declare.