

# Revista Portuguesa de Cardiologia Portuguese Journal of Cardiology www.revportcardiol.org



# IMAGE IN CARDIOLOGY

# High-risk pulmonary embolism with right heart thrombi\*

# Tromboembolia pulmonar de risco elevado com trombos na cavidade auricular direita

F.átima Saraiva<sup>a,\*</sup>, Isabel Fonseca<sup>b</sup>, Rui Martins<sup>a</sup>, Lino Gonçalves<sup>a</sup>, Luís Augusto Providência<sup>a</sup>

Received 18 August 2011; accepted 23 September 2011 Available online 21 April 2012

# Case report

We report the case of an 82-year-old female patient, institutionalized, obese, hypertensive, and with left hemiparesis due to recent stroke (less than a month previously), who was referred for breathing difficulties and hemodynamic instability. On physical examination, she was conscious but confused and uncooperative, cyanotic, tachypneic (38 cpm), subfebrile (37.3 °C), hypotensive (84/34 mm Hg) and tachycardic (120–130 bpm). Auscultation revealed diffuse wheezing and rhonchi and a grade II systolic murmur, more audible over the left sternal border. The patient also had moderate edema of both ankles.

Blood gas analysis detected severe respiratory alkalosis. The ECG showed sinus rhythm, with left and right bundle branch block. Relevant laboratory results included elevated troponin I, D-dimers and BNP. Echocardiography revealed severe right chamber dilatation, depressed right ventricular systolic function (tricuspid annular plane systolic excursion:

11 mm) and multiple cylindrical formations inside the right atrium, suggestive of thrombi (Figs. 1 and 2). There was mild tricuspid regurgitation and pulmonary artery systolic pressure was 45 mm Hg. In the light of these findings, further diagnostic exams were considered unnecessary and a diagnosis of high-risk pulmonary thromboembolism (PTE) was assumed. Anticoagulation with heparin was immediately begun, together with inotropic support with dopamine. In view of the patient's limited functional status and recent ischemic stroke, it was decided not to perform fibrinolysis or embolectomy and she died two days later.

Detection of right heart thrombi on transthoracic echocardiography in the context of PTE is uncommon (4–18%),<sup>1,2</sup> although it is more frequent in high-risk PTE and is a marker of poor prognosis.<sup>3,4</sup> In such cases, fibrinolysis and/or embolectomy should be performed as early as possible, followed by effective anticoagulation with heparin; anticoagulation alone is not effective. Without treatment mortality is 80–100%.<sup>5</sup>

E-mail address: saraiva.fatima@gmail.com (F.átima Saraiva).

a Serviço de Cardiologia, Centro Hospitalar Universitário de Coimbra, Coimbra, Portugal

<sup>&</sup>lt;sup>b</sup> Serviço de Medicina, Centro Hospitalar Universitário de Coimbra, Coimbra, Portugal

<sup>†</sup> Please cite this article as: Saraiva, F; Tromboembolia pulmonar de risco elevado com trombos na cavidade auricular direita. Rev Port Cardiol 2012. doi:10.1016/j.repc.2011.09.024

<sup>\*</sup> Corresponding author.

400 F.átima Saraiva et al.

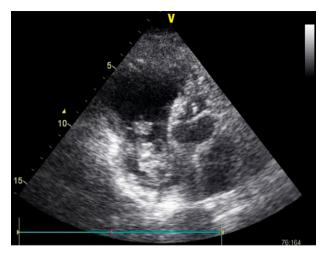

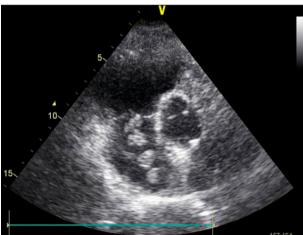

Figures 1 and 2 Multiple thrombi inside the right atrium.

## Conflicts of interest

The authors have no conflicts of interest to declare.

## References

- Casazza F, Bongarzoni A, Centonze F, et al. Prevalence and prognostic significance of right-sided cardiac mobile thrombi in acute massive pulmonary embolism. Am J Cardiol. 1997;79: 1433-5
- 2. Ferrari E, Benhamou M, Berthier F, et al. Mobile thrombi of the right heart in pulmonary embolism: delayed disappearance after thrombolytic treatment. Chest. 2005;127:1051-3.
- 3. Rose PS, Punjabi NM, Pearse DB. Treatment of right heart thromboemboli. Chest. 2002;121:806–14.
- 4. Chartier L, Bera J, Delomez M, et al. Free-floating thrombi in the right heart: diagnosis, management, and prognostic indexes in 38 consecutive patients. Circulation. 1999;99:2779–83.
- 5. Kinney EL, Wright RJ. Efficacy of treatment of patients with echocardiographically detected right-sided heart thrombi: a meta-analysis. Am Heart J. 1989;118:569–73.