

Revista Portuguesa de **Cardiologia**Portuguese Journal of **Cardiology**

www.revportcardiol.org



CASE REPORT

Cardiac ¹²³I-MIBG scintigraphy and arrhythmic risk in left ventricular noncompaction

Sílvia Marta Oliveira^{a,b,*}, Elisabete Martins^{a,b}, Ana Oliveira^c, Teresa Pinho^{a,b}, Cristina Gavina^{a,b}, Teresa Faria^c, José Carlos Silva-Cardoso^{a,b}, Jorge Pereira^c, Maria Júlia Maciel^{a,b}

- a Cardiology Department, Hospital de São João, Porto, Portugal
- ^b Faculty of Medicine, Porto University, Porto, Portugal

Received 7 July 2011; accepted 8 September 2011

KEYWORDS

Cardiac ¹²³I-MIBG scintigraphy; Left ventricular noncompaction; Arrhythmias Abstract Left ventricular noncompaction is an unusual but increasingly recognized cardiomy-opathy, the etiology of which is still not definitely established. Clinical presentation includes a wide spectrum of scenarios, including heart failure, thromboembolism and malignant arrhythmias, with half of deaths occurring suddenly. Early detection of LVNC is therefore essential to prevent sudden cardiac death. To our knowledge, this is the first report of the presence of cardiac sympathetic nervous dysfunction, assessed by ¹²³iodine-metaiodobenzylguanidine myocardial scintigraphy, in a patient with LVNC, preserved left ventricular systolic function and exercise-induced nonsustained ventricular tachycardia. This finding may be related to the increased arrhythmic risk observed in this cardiomyopathy, giving a new insight into the pathophysiology of LVNC.

© 2011 Sociedade Portuguesa de Cardiologia. Published by Elsevier España, S.L. All rights reserved.

PALAVRAS-CHAVE

Cintigrafia cardíaca com ¹²³I-MIBG; Miocárdio não-compactado; Arritmias

Cintigrafia cardíaca com 123 I-MIBG e risco arrítmico no miocárdio não-compactado

Resumo O miocárdio não-compactado (MNC) é uma miocardiopatia que, embora rara, tem sido gradualmente mais descrita. O espectro de apresentação clínica é variável, incluindo insuficiência cardíaca, fenómenos tromboembólicos e arritmias, sendo que metade das mortes ocorre subitamente (MSC). Por conseguinte, o diagnóstico precoce e correto do MNC é fundamental para a prevenção da MSC. O presente artigo ilustra pela primeira vez a presença de disfunção neuronal simpática, avaliada por cintigrafia cardíaca com ¹²³I-metaiodobenzilguinadina, num doente com MNC, função sistólica ventricular esquerda preservada e taquicardia não sustentada induzida pelo esforço. A presença de alterações na actividade adrenérgica cardíaca pode

E-mail address: silviamartaoliveira@hotmail.com (S.M. Oliveira).

^c Nuclear Medicine Department, Hospital de São João, Porto, Portugal

^{*} Corresponding author.

248 S.M. Oliveira et al.

estar relacionada com o maior risco arrítmico característico desta miocardiopatia, podendo contribuir para o melhor esclarecimento da sua patofisiologia.

© 2011 Sociedade Portuguesa de Cardiologia. Publicado por Elsevier España, S.L. Todos os direitos reservados.

Introduction

Left ventricular noncompaction (LVNC) is a genetic primary cardiomyopathy characterized by a distinctive spongy appearance of the myocardium due to prominent trabeculations and deep intertrabecular recesses. These features are usually more prominent in the apex and/or mid segments of both left ventricular (LV) inferior and lateral walls. Although the cause of LVNC is not completely understood, the disease appears to result from intrauterine arrest of compaction of the loose myocardial meshwork. Heart failure (HF), arrhythmias and thromboembolic events are frequent clinical manifestations and also major morbidity factors during long-term follow-up. In this case report, we describe for the first time the evidence of abnormal cardiac sympathetic nervous function through ¹²³iodine-metaiodobenzylguanidine myocardial scintigraphy (123 I-MIBG) in a patient with preserved LV systolic function and exercise-induced nonsustained ventricular tachycardia.

Case report

An asymptomatic 32-year-old man with a family history of sudden cardiac death (SCD) (mother and maternal uncle died

at ages 33 and 30, respectively) with no relevant findings on physical examination, underwent a routine transthoracic echocardiogram that revealed a non-enlarged LV (end-diastolic diameter of 56 mm) with features suggestive of LVNC (Fig. 1) and normal LV systolic and diastolic function (LV ejection fraction of 66%).

For additional morphological characterization, cardiac magnetic resonance (CMR) imaging was carried out (Fig. 2), further substantiating the diagnostic hypothesis of LVNC. No delayed-contrast hyperenhancement indicative of myocardial fibrosis was observed (Fig. 2, right).

In order to evaluate the arrhythmic risk, 24-h ambulatory electrocardiographic (Holter) monitoring and an exercise stress test were scheduled. While the former did not show any abnormality, the latter disclosed exercise-induced nonsustained ventricular tachycardia (VT) (Fig. 3).

In an attempt to clarify the pathophysiology of this unusual cardiomyopathy, single-photon emission computed tomography (SPECT) imaging of the heart was performed, using ¹²³I-MIBG. At that time, the patient was not taking any medication. While cardiac ¹²³I-MIBG uptake was normal (late heart-to-mediastinum ratio [HMR] of 2.01), a significant increase in ¹²³I-MIBG washout rate (WR) was observed

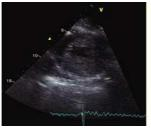

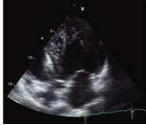

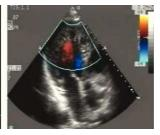

Figure 1 Two-dimensional echocardiogram in short-axis view at end-systole (left) and apical 5-chamber view at end-diastole (middle), with trabeculated myocardium mainly involving the left ventricular apex and septal and lateral wall. Intertrabecular spaces are perfused from the ventricular cavity, as visualized on color Doppler imaging (right).

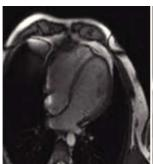

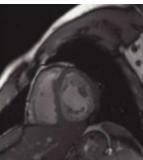

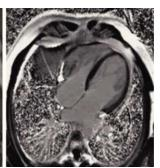

Figure 2 Four-chamber (left) and short-axis (middle) steady-state free precession cine magnetic resonance image in end-diastole, confirming noncompaction of the left ventricle. Right: cardiac magnetic resonance four-chamber view after gadolinium administration, revealing no myocardial delayed enhancement.

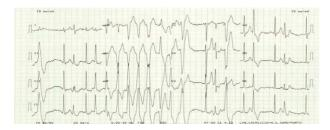

Figure 3 Electrocardiogram tracing with exercise-induced nonsustained ventricular tachycardia (at 6 min 30 s of exercise).

(43.5%, vs the normal value <30%), suggesting cardiac sympathetic nervous dysfunction (Fig. 4).

Given the clinical and imaging findings in addition to the family history of SCD, an implantable cardioverterdefibrillator was implanted. In addition, beta-blocker therapy was instituted, despite the patient's normal LV systolic function and sinus bradycardia, in view of the presence of exercise-induced arrhythmia and cardiac adrenergic hyperactivity.

A neuromuscular assessment was scheduled as well as family screening. At two years of follow-up, the patient remains asymptomatic, without evidence of LV dysfunction.

Discussion

Isolated left ventricular noncompaction, albeit rare, is an increasingly recognized cardiomyopathy. The etiology of LVNC is still not definitely established. Premature arrest in the normal process of myocardial compaction during fetal ontogeny is the most widely acknowledged hypothesis. 1,2 The prevalence reported in the largest series of adult patients with LVNC was 0.014%,3 but since this value may reflect selection bias, the true prevalence of this disease is still unknown. Presentation of LVNC involves a wide spectrum of clinical scenarios, including heart failure, thromboembolic events, supraventricular or ventricular arrhythmias, conduction disturbances, and even sudden death. Age at diagnosis is also variable, with cases identified during the prenatal period and in nonagenarian patients. Echocardiography is considered one of the main imaging modalities for diagnosis and the most frequently used echocardiographic criteria are those proposed by Jenni et al.4 and Stollberger et al.5 CMR imaging is increasingly recognized as an important technique in this field, providing information on myocardial morphology and tissue characteristics and also noninvasively documenting the presence and extent of myocardial fibrosis through delayed-enhancement sequences. Specific CMR criteria for the diagnosis of pathological LVNC have been recommended.⁶ Prognosis may be poor, especially for those who have symptoms of heart failure, a history of sustained ventricular tachycardia or an enlarged left atrium, with half of deaths occurring suddenly.³ One of the major implications of early detection of LVNC is the possibility of preventing SCD. However, identifying patients most at risk of death and most likely to benefit from currently available treatment remain a challenge. Specific factors for risk stratification of SCD in LVNC have not been fully identified. In addition to LV systolic dysfunction, other factors should be considered for identification of patients at high risk of SCD, such as nonsustained VT on 24-h Holter recording, positive family history, syncope or inducible VT/ventricular fibrillation.7

Impaired cardiac adrenergic innervation, as assessed by ¹²³I-MIBG imaging, is strongly related to mortality in patients with HF, independently of its cause. Abnormalities in ¹²³I-MIBG imaging have also been demonstrated in patients with more uncommon entities, such as syndrome X, Brugada syndrome and idiopathic ventricular fibrillation. We performed 123 I-MIBG cardiac scintigraphy in order to elucidate the pathophysiology of LVNC. The most commonly used myocardial 123 I-MIBG indices are HMR and myocardial WR. Late HMR combines information on neuronal function from uptake to release through the storage vesicle at nerve terminals, while WR is an index of sympathetic activity in terms of the ability to store norepinephrine. An increase in cardiac ¹²³I-MIBG WR represents enhanced norepinephrine spillover from sympathetic nerve endings. A strong relationship between late HMR and occurrence of major cardiac events in heart failure patients has been consistently observed.^{8,9} This prognostic indicator was independent of LV ejection fraction. Besides late HMR, other 123 I-MIBG parameters have also been reported as having prognostic value: in chronic heart failure patients, 123 I-MIBG WR was also reported to be a powerful predictor of SCD in patients with mild to moderate chronic heart failure, independently of LV ejection fraction. 10 123 I-MIBG imaging also provides

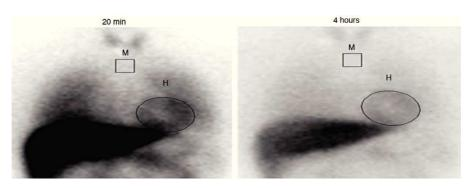

Figure 4 Cardiac 123 iodine-metaiodobenzylguanidine washout rate computed on planar images reflecting the percentage change in cardiac activity from early (20 min, left) to late images (4 h, right), according to the formula: washout rate = [((H-M) early - (H-M) late)/(H-M) early] \times 100 (%). H: heart; M: mediastinum.

250 S.M. Oliveira et al.

independent prognostic information in patients with heart failure with preserved ejection fraction.¹¹

Abnormally decreased ¹²³I-MIBG uptake and increased WR have been observed in a patient with LVNC and severely reduced LV systolic function who suffered cardiac arrest. ¹² We now report the presence of abnormal cardiac sympathetic neurotransmission in a patient suffering from LVNC but presenting preserved systolic function. Late HMR is an index of sympathetic denervation and is usually altered with more severe heart failure, which may explain its normal value in our patient.

The presence of cardiac adrenergic dysfunction gives a new insight into the pathophysiology of LVNC, as this may be related to the increased arrhythmic risk observed in this unusual cardiomyopathy. This finding further supported the decision to implant an ICD, also in view of the patient's strong positive family history for SCD and exercise-induced nonsustained TV.

Conclusions

Left ventricular noncompaction is a cardiomyopathy characterized by a distinctive morphological appearance of the LV myocardium. No definite information is currently available regarding its true etiology and natural history. Abnormal cardiac sympathetic neurotransmission seems to play a role in the pathophysiology of this entity, possibly explaining the increased arrhythmic risk. Nevertheless, further studies are needed in order to validate this hypothesis.

Conflicts of interest

The authors have no conflicts of interest to declare.

References

 Freedom RM, Yoo SJ, Perrin D, et al. The morphological spectrum of ventricular noncompaction. Cardiol Young. 2005;15:345-64.

- 2. Bartram U, Bauer J, Schranz D. Primary noncompaction of the ventricular myocardium from the morphogenetic standpoint. Pediatr Cardiol. 2007;28:325–32.
- Oechslin EN, Attenhofer Jost CH, Rojas JR, et al. Long-term follow-up of 34 adults with isolated left ventricular noncompaction: a distinct cardiomyopathy with poor prognosis. J Am Coll Cardiol. 2000;36:493–500.
- 4. Jenni R, Oechslin E, Schneider J, et al. Echocardiographic and pathoanatomical characteristics of isolated left ventricular non-compaction: a step towards classification as a distinct cardiomyopathy. Heart. 2001;86:666–71.
- Stollberger C, Finsterer J, Blazek G. Left ventricular hypertrabeculation/noncompaction and association with additional cardiac abnormalities and neuromuscular disorders. Am J Cardiol. 2002;90:899–902.
- 6. Petersen SE, Selvanayagam JB, Wiesmann F, et al. Left ventricular non-compaction: insights from cardiovascular magnetic resonance imaging. J Am Coll Cardiol. 2005;46:101–5.
- Caliskan K, Szili-Torok T, Theuns DA, et al. Indications and outcome of implantable cardioverter-defibrillators for primary and secondary prophylaxis in patients with noncompaction cardiomyopathy. J Cardiovasc Electrophysiol. 2011;22:898–904.
- Agostini D, Verberne HJ, Burchert W, et al. I-123-mIBG myocardial imaging for assessment of risk for a major cardiac event in heart failure patients: insights from a retrospective European multicenter study. Eur J Nucl Med Mol Imaging. 2008;35:535-46.
- Verberne HJ, Brewster LM, Somsen GA, et al. Prognostic value of myocardial ¹²³I-metaiodobenzylguanidine (MIBG) parameters in patients with heart failure: a systematic review. Eur Heart J. 2008;29:1147–59.
- 10. Tamaki S, Yamada T, Okuyama Y, et al. Cardiac iodine-123 metaiodobenzylguanidine imaging predicts sudden cardiac death independently of left ventricular ejection fraction in patients with chronic heart failure and left ventricular systolic dysfunction: results from a comparative study with signalaveraged electrocardiogram, heart rate variability, and QT dispersion. J Am Coll Cardiol. 2009;53:426-35.
- 11. Katoh S, Shishido T, Kutsuzawa D, et al. Iodine-123-metaiodobenzylguanidine imaging can predict future cardiac events in heart failure patients with preserved ejection fraction. Ann Nucl Med. 2010;24:679–86.
- 12. Kaneda T, Shimizu M, Ino H, et al. Images in cardiovascular medicine. Adult patient with isolated noncompaction of ventricular myocardium. Circulation. 2005;112:e96-7.