

## Revista Portuguesa de **Cardiologia**Portuguese Journal of **Cardiology**

www.revportcardiol.org



IMAGE IN CARDIOLOGY

## Simultaneous acute closure of the right coronary artery and left anterior descending artery in a young male



Encerramanto agudo simultâneo da artéria coronária direita e da artéria descendente anterior esquerda num homem jovem

Ewa Szczerba, Karol Zbroński\*, Zenon Huczek, Robert Kowalik, Grzegorz Opolski

First Department of Cardiology, Medical University of Warsaw, Warsaw, Mazovia, Poland

Received 15 January 2016; accepted 20 June 2016 Available online 14 December 2016

A 28-year-old man with no cardiovascular history or cardiovascular risk factors, who denied cigarette smoking or taking any medications, drugs, supplements or steroids, was referred to the cardiology department after an out-of-hospital cardiac arrest preceded by a four-hour angina episode. The initial rhythm (ventricular fibrillation) was successfully defibrillated. Subsequently, the electrocardiogram suggested inferior and inferobasal ST-elevation myocardial infarction (Figure 1).

The coronary angiogram showed simultaneous acute thrombosis of the right coronary artery (RCA) (Figure 2a) and of the left anterior descending (LAD) artery (Figure 3a). Initially, to visualize suspected plaque rupture and to aid the decision whether to implant stents, multiple aspiration thrombectomies were performed, resulting in removal of substantial amounts of thrombotic material (Figure 4). After intravenous and intracoronary admin-

istration of abciximab, an everolimus-eluting stent was implanted into the RCA, restoring good epicardial coronary flow (Figure 2b). In the LAD spontaneous reperfusion occurred, revealing a massive thrombus (Figure 3b). After aspiration thrombectomy, a stent was implanted (Figure 3c). Echocardiographic examination revealed inferior wall and basal septal akinesis with ejection fraction of 35%. Right ventricular enlargement (5.4 cm in apical 4-chamber view) and hypokinesis (tricuspid annular plane systolic excursion [TAPSE] 14 mm) were present. Right ventricular function was improved on control echocardiography (TAPSE 27 mm).

Additional diagnostics available in our center failed to identify the cause of massive thrombus formation in both coronary arteries. An inflammatory etiology causing massive atherosclerotic plaque destabilization seemed unlikely, as Creactive protein levels were normal on admission (Table 1). The patient was referred to the hematological department due to suspicion of thrombophilia.

E-mail address: karol.zbronski@gmail.com (K. Zbroński).

<sup>\*</sup> Corresponding author.

70 E. Szczerba et al.

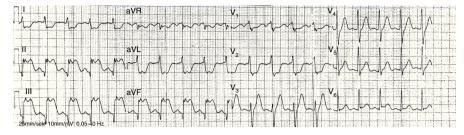

**Figure 1** Teletransmitted electrocardiogram demonstrating inferior and inferobasal ST-elevation myocardial infarction and suggesting closure of the right coronary artery.

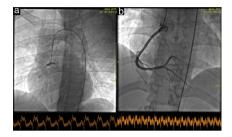

Figure 2 Acute thrombosis of the right coronary artery, TIMI flow 0 (a); status following stent implantation, TIMI flow 3 (b).

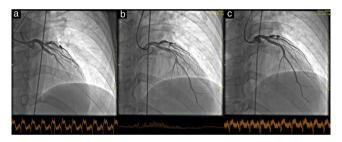

Figure 3 Acute thrombosis of the left anterior descending artery, TIMI flow 0 (a); spontaneous reperfusion revealing a massive thrombus in segment 7 (b); status following stent implantation, TIMI flow 3 (c).

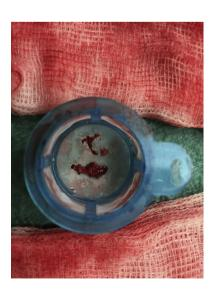

**Figure 4** Thrombotic material retrieved via aspiration thrombectomies.

Table 1	Selected baseline la	borat	ory results.	
Total cholesterol (mg/dl)			144	
LDL cholesterol (mg/dl)			75	
HDL cholesterol (mg/dl)			52	
Triglycerides (mg/dl)			86	
C-reactive protein (mg/l)			1.7	
Fibrinogen (mg/dl)				200
Glucose (mg/dl)				83
TSH (μIU/ml)			2.93	
Creatinine (mg/dl)				1.03
HDL: high-density lipoprotein; LDL: low-density				lipoprotein;

## Ethical disclosure

TSH: thyroid-stimulating hormone.

**Protection of human and animal subjects.** The authors declare that no experiments were performed on humans or animals for this study.

**Confidentiality of data.** The authors declare that they have followed the protocols of their work center on the publication of patient data.

**Right to privacy and informed consent.** The authors declare that no patient data appear in this article.

## Conflicts of interest

The authors have no conflicts of interest to declare.