



CASE REPORT

Noncompaction and embolic myocardial infarction: The importance of oral anticoagulation



Giovanni Pulignano^{a,*}, Maria Denitza Tinti^a, Stefano Tolone^a, Carmine Musto^b,
Lucia De Lio^a, Paolo Giuseppe Pino^a, Giovanni Minardi^a, Roberto Violini^b,
Massimo Uguccioni^a

^a *Cardiology 1/CCU, S. Camillo Hospital, Rome, Italy*

^b *Interventional Cardiology, S. Camillo Hospital, Rome, Italy*

Received 5 October 2014; accepted 2 January 2015

Available online 7 July 2015

KEYWORDS

Left ventricular
noncompaction;
Embolism;
Heart failure;
Myocardial infarction

Abstract Left ventricular noncompaction (LVNC) is characterized by left ventricular (LV) hypertrabeculations and is associated with heart failure, arrhythmias and embolism. We report the case of a 67-year-old LVNC patient, under oral anticoagulation (OAC) therapy for apical thrombosis. After she discontinued OAC, the thrombus involved almost the whole of the left ventricle; in a few months her condition worsened, requiring hospitalization, and despite heparin infusion she experienced myocardial infarction (MI), caused by embolic occlusion of the left anterior descending artery. Although infrequent as a complication of LVNC, and usually attributable to microvascular dysfunction, in this case MI seems due to coronary thromboembolism from dislodged thrombotic material in the left ventricle.

© 2014 Sociedade Portuguesa de Cardiologia. Published by Elsevier España, S.L.U. All rights reserved.

PALAVRAS-CHAVE

Não compactação
ventricular esquerda;
Embolia;
Insuficiência
cardíaca;
Enfarte do miocárdio

Não-compactação e enfarte do miocárdio embólico: a importância da anticoagulação oral

Resumo A não compactação ventricular esquerda (NCVE) é caracterizada por hipertrabeculações ventriculares esquerdas (VE) e está associada à insuficiência cardíaca, arritmias e embolias. Divulgamos o caso de uma doente de 67 anos com NCVE e em terapêutica de anticoagulação oral (ACO) por trombose apical. Como descontinuou a anticoagulação oral o trombo envolveu quase todo o VE; em poucos meses a sua situação piorou necessitando

* Corresponding author.

E-mail address: gipulig@yahoo.it (G. Pulignano).

internamento e – apesar da infusão com heparina – sofreu um enfarte do miocárdio (EM), causado por oclusão embólica da DAE. Embora seja pouco frequente tal como a complicação por NCVE e seja geralmente atribuível à disfunção microvascular, o EM parece ser, neste caso, devido ao tromboembolismo coronário a partir do trombo do VE.

© 2014 Sociedade Portuguesa de Cardiologia. Publicado por Elsevier España, S.L.U. Todos os direitos reservados.

Case report

Isolated left ventricular noncompaction (LVNC) is a form of cardiomyopathy resulting from persistence of fetal trabeculations and intertrabecular recesses within ventricular myocardium. The clinical features associated with LVNC consist of left ventricular (LV) systolic dysfunction, arrhythmias, and thromboembolic events. We report the case of a 67-year-old woman admitted to the emergency department with acute aphasia, dyspnea, and peripheral edema associated with recent-onset paroxysmal atrial fibrillation (AF) with high ventricular rate. After anticoagulation with unfractionated heparin (UFH), she was converted to stable sinus rhythm with intravenous (IV) amiodarone. She was then admitted to the intensive coronary care unit (ICCU) and treated with IV inotropes and diuretics, resulting in prompt recovery from aphasia and improvement in congestion. The echocardiogram showed a markedly dilated left ventricle with hypertrabeculation of the apex and of the inferior-inferolateral segments (noncompacted/compacted ratio 2:1), severely reduced ejection fraction (EF) (22%), and an apical thrombus. No significant carotid artery disease was found on Doppler echocardiography. She underwent implantation of an implantable cardioverter-defibrillator and was discharged in NYHA class II, under standard heart failure therapy including oral anticoagulation (OAC), with no evidence of thrombosis (Figure 1). Twelve months later, due to a major depressive episode, the patient failed to attend

the scheduled heart failure clinic (HFC) follow-up and discontinued OAC. Due to recurrent dyspnea and fatigue she presented to the HFC, where an echocardiogram showed a massive LV thrombosis (Figure 2), so she was admitted to the ICCU and IV UFH was started. After two days the patient complained of chest pain; as the ECG showed marked ST segment elevation in V3-V6 she was referred to the catheterization lab. Coronary angiography revealed a thrombotic occlusion of the mid segment of the left anterior descending artery (Figure 3A); the clot was aspirated and no significant coronary artery disease (CAD) was found (Figure 3B and C). A marked increase in plasma troponin I was observed, confirming the diagnosis of acute embolic myocardial infarction (MI). Her EF fell to 15% and after two days she became hypotensive despite intra-aortic balloon pump and inotropic support, with cardiogenic shock and acute kidney failure. She was considered for a left ventricular assist device, but sepsis and multiorgan failure occurred, and death followed 25 days later.

Discussion

LVNC is associated with HF, arrhythmias and embolism. Cardioembolic events are not uncommon, as trabecular recesses and depressed systolic function predispose to thrombosis, but presentation as an acute coronary syndrome (ACS) is rather unexpected.¹ Previous observations suggested that in patients with reported myocardial

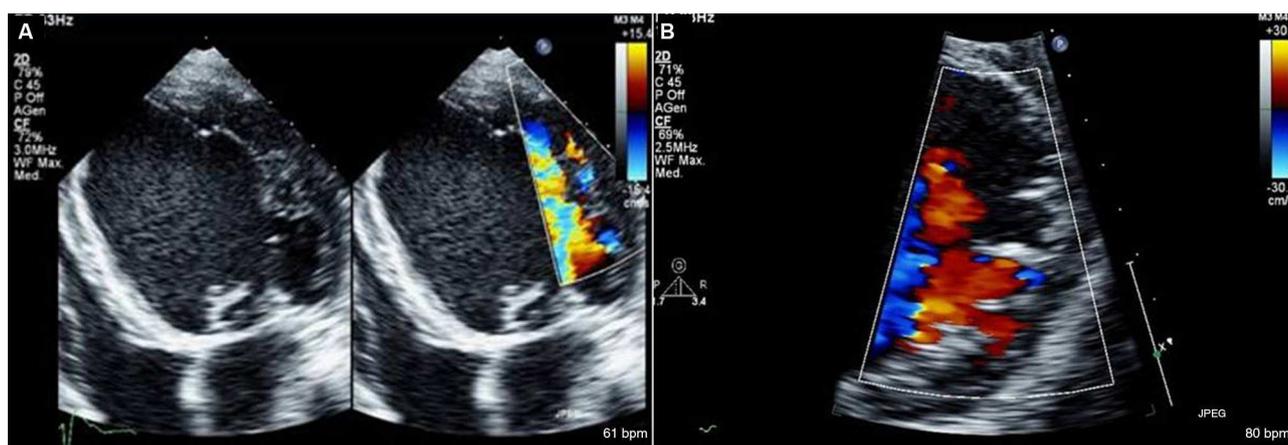

Figure 1 (A) Apical 4-chamber view and (B) parasternal short-axis view of mid segments showing intertrabecular recesses filled with blood in the anterolateral segments.



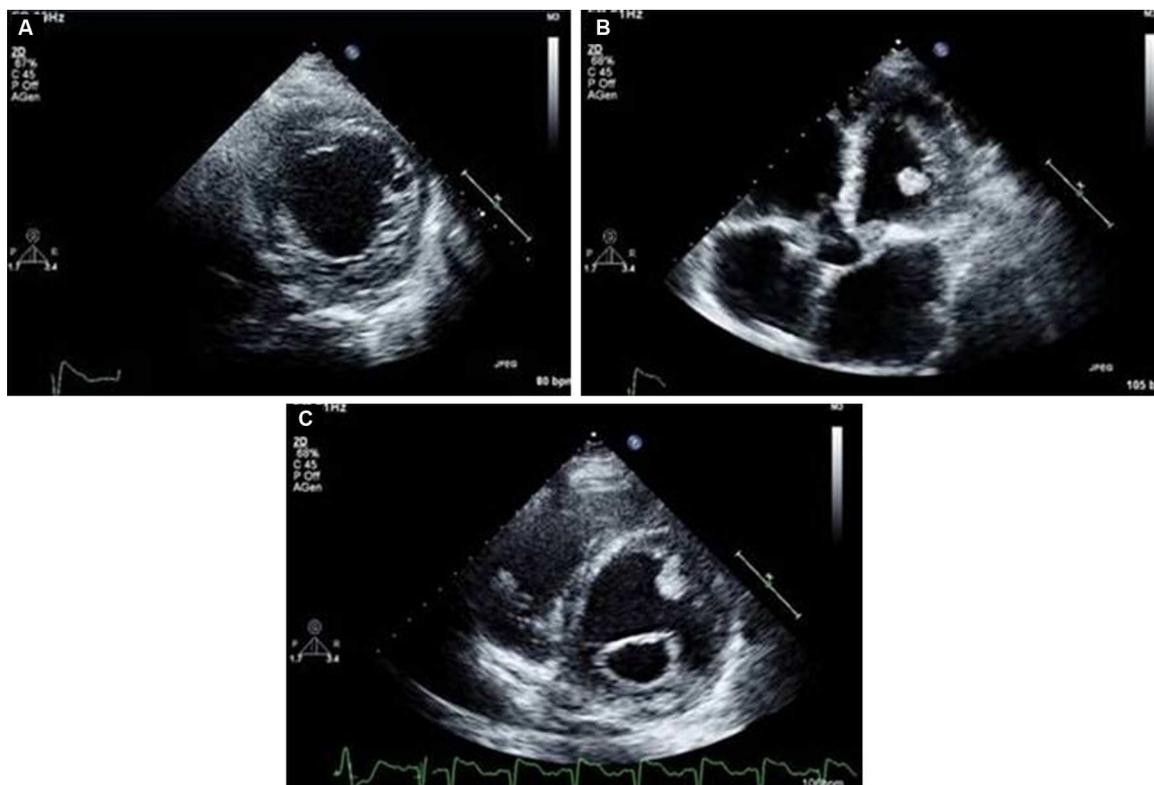

Figure 2 (A) Parasternal short-axis view of the mid segments. Two-layered structure of the thickened myocardium, with deep trabecular recesses in inferior, inferolateral and anterolateral segments; (B) apical 5-chamber view showing a floating thrombotic mass; (C) parasternal short-axis view showing thrombotic masses in the basal and mid segments of the anterior wall of the left ventricle.

infarction and LVNC, ischemia is mainly related to CAD and does not appear to be relevant to LVNC.² However, in the small number of reported cases of ACS in LVNC patients with no evidence of coronary stenosis or LV thrombosis, myocardial infarction was described as a consequence of microvascular dysfunction, as LVNC patients exhibit decreased coronary flow reserve in both compacted and noncompacted LV segments³ and subendocardial perfusion defects despite normal coronary arteries.⁴ In a few of them embolism from thrombosis of the LV chamber was

suggested, but with no reported evidence of intracavitary thrombus.⁵ In our patient, significant angiographic CAD was absent and the evidence of LV thrombosis itself strongly supports embolism as the most likely etiology. Although MI as an embolic complication is relatively infrequent, stroke and/or embolism occur in at least 15% of LVNC patients, mostly in those with advanced HF and AF,⁶ which implies that OAC is worth starting in the presence of predisposing factors. Nevertheless, in the absence of such conditions, cardioembolic events are rare, and stroke and/or embolism

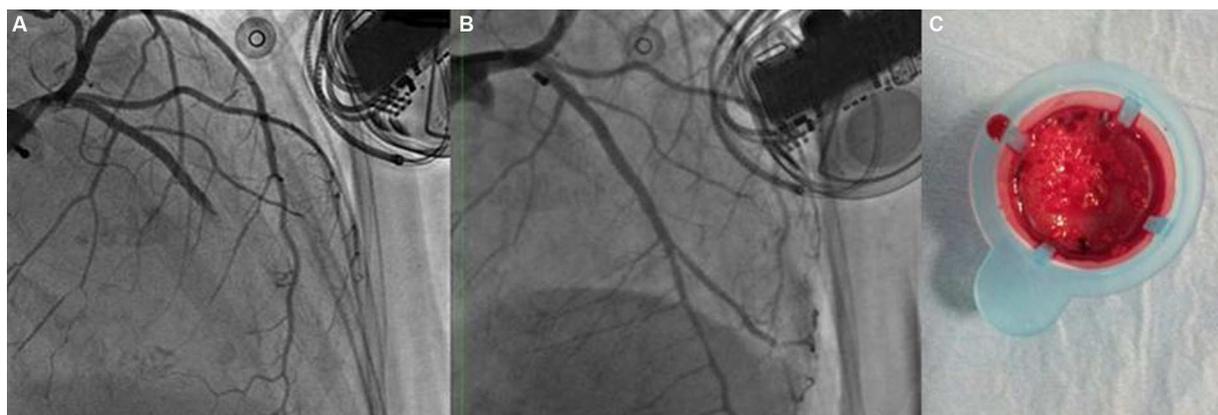

Figure 3 (A) Left coronary angiogram showing a thrombotic total occlusion in the mid segment of the left anterior descending artery (LAD); (B) left coronary angiogram following percutaneous coronary intervention showing no significant stenoses; (C) thrombotic material retrieved from the LAD by thrombus aspiration.

may also have an atherosclerotic cause. Hence, the embolic risk in LVNC patients with systolic dysfunction in sinus rhythm is largely unknown and OAC is mainly an individual therapeutic choice, mandatory in those with evidence of LV thrombosis, or a prudent option in primary prevention for those at the highest risk of embolization.⁷ In our case OAC was initially prescribed because of a previous transient ischemic attack with LV thrombosis, and paroxysmal AF.

In conclusion, this case suggests that, although infrequent, ACS is a possible manifestation of LVNC-related embolism, and so an embolic etiology should be kept in mind in differential diagnosis between atherosclerosis in LVNC patients presenting with MI. Careful attention should be paid to embolic risk stratification and the need for OAC in such patients.

Ethical disclosures

Protection of human and animal subjects. The authors declare that no experiments were performed on humans or animals for this study.

Confidentiality of data. The authors declare that no patient data appear in this article.

Right to privacy and informed consent. The authors declare that no patient data appear in this article.

Conflicts of interest

The authors have no conflicts of interest to declare.

References

1. Oechslin E, Jenni R. Left ventricular non-compaction revisited: a distinct phenotype with genetic heterogeneity? *Eur Heart J*. 2011;32:1446–56.
2. Correia E, Santos LF, Rodrigues B, et al. Noncompaction of the myocardium in a patient with acute myocardial infarction. *Arq Bras Cardiol*. 2010;94:e62–4, e125–e127.
3. Jenni R, Wyss CA, Oechslin EN, et al. Isolated ventricular noncompaction is associated with coronary microcirculatory dysfunction. *J Am Coll Cardiol*. 2002;39:450–4.
4. Soler R, Rodriguez E, Monserrat L, et al. MRI of subendocardial perfusion deficits in isolated left ventricular noncompaction. *J Comput Assist Tomogr*. 2002;26:373–5.
5. Everett ME, Kirkpatrick JN, Lang RM. Noncompaction of the myocardium complicated by coronary artery embolism. *J Am Soc Echocardiogr*. 2005;18:194–6.
6. Stöllberger C, Blazek G, Dobias C, et al. Frequency of stroke and embolism in left ventricular hypertrabeculation/noncompaction. *Am J Cardiol*. 2011;108:1021–3.
7. Fazio G, Corrado G, Zachara E, et al. Anticoagulant drugs in noncompaction: a mandatory therapy? *J Cardiovasc Med (Hagerstown)*. 2008;9:1095–7.