

## Revista Portuguesa de **Cardiologia**Portuguese Journal of **Cardiology**

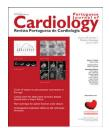

www.revportcardiol.org

IMAGE IN CARDIOLOGY

## Fetal and neonatal cardiac mass: Difficulties in reaching the diagnosis



Massa cardíaca fetal e neonatal: desafio diagnóstico

Marisa Pereira<sup>a,\*</sup>, Ana Carriço<sup>b</sup>, Carla Ramalho<sup>c,d,e</sup>, Maria do Bom-Sucesso<sup>f</sup>, Jorge Casanova<sup>g</sup>, Sofia Granja<sup>a</sup>

- <sup>a</sup> Serviço de Cardiologia Pediátrica, Centro Hospitalar Universitário de São João, Porto, Portugal
- <sup>b</sup> Serviço de Cardiologia Pediátrica, Centro Hospitalar de Vila Nova de Gaia e Espinho, Vila Nova de Gaia, Portugal
- <sup>c</sup> Serviço de Ginecologia-Obstetrícia, Centro Hospitalar Universitário de São João, Porto, Portugal
- <sup>d</sup> Departamento de Ginecologia-Obstetrícia e Pediatria, Faculdade de Medicina da Universidade do Porto, Portugal
- e i3S Instituto de Investigação e Inovação em Saúde, Universidade do Porto, Portugal
- f Serviço de Oncologia Pediátrica, Centro Hospitalar Universitário de São João, Porto, Portugal
- <sup>9</sup> Serviço de Cirurgia Cardiotorácica, Centro Hospitalar Universitário de São João, Porto, Portugal

Received 23 October 2023; accepted 30 October 2023 Available online 19 March 2024

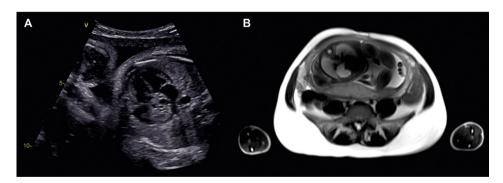

Figure 1 Prenatal imaging study. (A) Fetal echocardiogram image showing a large (2 cm×2 cm) and well-circumscribed lesion with heterogeneous content at the right atrium level, extending to the upper mediastinum, suspicious of teratoma. (B) Fetal magnetic resonance image showing a mass on the right atrium with hypersignal in T2, hyposignal in T1, and no fat, suggestive of hemangioma.

<sup>\*</sup> Corresponding author.

E-mail address: marisadcpereira@gmail.com (M. Pereira).

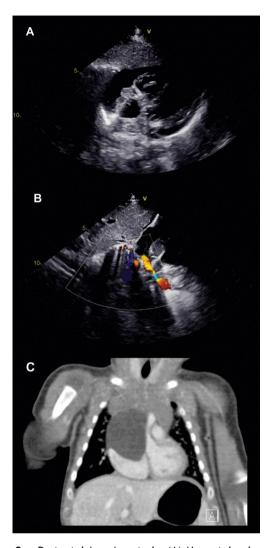

Figure 2 Postnatal imaging study. (A) Neonatal echocardiogram image showing a large and well-circumscribed lesion with heterogeneous content, suspicious of teratoma. (B) Neonatal echocardiogram image showing extrinsic compression of the superior vena cava by the large lesion. (C) Cardiac CT angiography image showing an intrapericardial lymphatic malformation (no macroscopic fat, calcifications, or significant enhancement after contrast).

A 30-year-old pregnant woman was referred for fetal echocardiography at 32 weeks of gestation after the identification of a cardiac mass on obstetric ultrasound.

The fetal echocardiogram identified a large  $(2 \text{ cm} \times 2 \text{ cm})$ , heterogeneous, and well-circumscribed lesion in the right atrium, extending to the upper mediastinum, suspected to be a teratoma (Figure 1A), otherwise with normal heart anatomy and function. For better imaging characterization, fetal magnetic resonance imaging was performed, revealing a mass on the right atrium (hypersignal in T2, hyposignal in T1, no fat) suggestive of hemangioma (Figure 1B).

A boy weighing 2670 grams was spontaneously delivered at 37 weeks of gestation.

The neonatal echocardiogram resembled the prenatal findings (Figure 2A/B). Cardiac CT angiography was then performed, suggesting an intrapericardial lymphatic malformation (no macroscopic fat, calcifications or significant enhancement after contrast) (Figure 2C).

Due to rapid mass growth with pericardial effusion and extrinsic compression of the superior vena cava, the patient underwent cardiac surgery at four months of age with total macroscopic excision of the mass. The pathological examination was consistent with a mature teratoma.

This case highlights the diagnostic challenge posed by fetal and neonatal cardiac masses. While recent advancements in non-invasive cardiac imaging techniques, such as cardiac magnetic resonance, have significantly improved diagnostic accuracy and prediction of tumor histotype, some masses may still manifest atypically or prove challenging to differentiate through imaging alone. Neoplasms such as teratomas and lymphatic malformations are both predominantly cystic and multiloculated masses, as observed in this case. Therefore, the definitive diagnosis still relies on histological analysis.

## Conflicts of interest

The authors have no conflicts of interest to declare.