

Revista Portuguesa de **Cardiologia**Portuguese Journal of **Cardiology**

www.revportcardiol.org



CASE REPORT

Dramatic reduction of ventricular tachycardia burden after dronedarone plus mexiletine treatment in a patient refractory to hybrid ablation



Manuel Frutos-López*, Alonso Pedrote, Juan Acosta-Martínez, Eduardo Arana-Rueda

Arrhythmias Unit, Cardiology Department, Virgen Del Rocío University Hospital, Seville, Spain

Received 5 June 2017; accepted 3 November 2017

KEYWORDS

Dronedarone; Mexiletine; Ventricular arrhythmias; Catheter ablation; Antiarrhythmic drugs **Abstract** Antiarrhythmic drugs are often the last resort for recurrent ventricular tachycardia refractory to catheter ablation in implantable cardioverter-defibrillator carriers. Amiodarone, alone or combined with mexiletine, is usually but not always highly effective, and its use is usually limited by systemic adverse effects. We present the case of a 62 years old man with recurrent ICD shocks due to a VT refractory to an endo-epicardial hybrid ablation. Starting of dronedarone plus mexiletine combination showed an excellent result.

© 2020 Sociedade Portuguesa de Cardiologia. Published by Elsevier España, S.L.U. This is an open access article under the CC BY-NC-ND license (http://creativecommons.org/licenses/by-nc-nd/4.0/).

PALAVRAS-CHAVE

Dronedarona; Mexiletina; Arritmias ventriculares; Ablação por cateter; Fármacos anti-arrítmicos

Redução dramática da carga da taquicardia ventricular após a dronedarona com tratamento com mexiletina num doente refratário a ablação híbrida

Resumo As drogas antiarrítmicas são frequentemente o último recurso para taquicardia ventricular (TV) recorrente refratária à ablação por cateter em portadores de cardioversor-desfibrilador implantável (CDI). A amiodarona, isolada ou combinada com mexiletina, é altamente, mas nem sempre, eficaz e o seu uso é geralmente limitado por efeitos adversos sistémicos. Apresentamos o caso de um homem de 62 anos com choques recorrentes do CDI devido a uma TV refratária a uma ablação híbrida endoepicárdica. O início da combinação de dronedarona e mexiletina mostrou um excelente resultado.

© 2020 Sociedade Portuguesa de Cardiologia. Publicado por Elsevier España, S.L.U. Este é um artigo Open Access sob uma licença CC BY-NC-ND (http://creativecommons.org/licenses/by-nc-nd/4.0/).

E-mail address: berdigon@hotmail.com (M. Frutos-López).

^{*} Corresponding author.

172 M. Frutos-López et al.

Introduction

Management of recurrent ventricular tachycardia (VT) in structural heart disease can be complex. A stepwise approach with antiarrhythmic drugs (AADs) as well as catheter ablation is frequently required. Amiodarone is the most effective AAD but its use is limited by its systemic adverse events. Dronedarone is an analog of amiodarone with fewer side effects and with proven efficacy in atrial fibrillation, but it has not been approved for VT treatment. Furthermore, no evidence has been reported of dronedarone added to mexiletine. We describe our experience with this combination.

Case report

A 62-year-old man with a mechanical aortic valve and an implantable cardioverter-defibrillator (ICD) implanted 13 years previously was referred to our arrhythmia unit due to episodes of refractory VT. The patient did not have coronary artery disease and left ventricular ejection fraction was 48%. Recurrent device therapies due to VT episodes were refractory to sotalol and to amiodarone plus beta-blockers combined with mexiletine, so in 2014 catheter ablation of the endocardial substrate was planned. Although no inducibility was achieved, one month later the patient experienced VT relapse that required intravenous procainamide. At discharge, amiodarone plus mexiletine was resumed, but episodes continued and amiodarone had to be withdrawn because of hyperthyroidism. After thyroid function was controlled, the patient was referred to a specialist VT ablation unit. Hybrid endocardial-epicardial ablation was performed with median sternotomy surgical access. Epicardial submitral and septal intramyocardial substrates were identified. Despite ablation, clinical VT related to a septal subprosthetic substrate remained inducible. Briefly, after the procedure, on beta-blockers plus mexiletine, VT episodes recurred and were aborted by ICD antitachycardia pacing and shocks. Given the setting of refractory VT, the patient was referred for heart transplantation. While he was on the waiting list, 400 mg twice daily of dronedarone was initiated, added to mexiletine 100 mg twice daily and biso-prolol 5 mg twice daily. Eleven months after dronedarone was started, the VT burden was dramatically reduced, only one ICD therapy was delivered, and the drug combination was well tolerated without adverse effects. The lower cutoff for the VT detection zone had been programmed for 36 intervals above 140 bpm (Figure 1).

Discussion

Dronedarone is a class III antiarrhythmic drug, a noniodinated analog of amiodarone, with proven efficacy in atrial fibrillation. 1 Amiodarone is to date the most effective drug for the management of malignant VT in ICD carriers, with a good cardiac safety profile. Its combination with mexiletine has been shown to increase efficacy, reducing the frequency of VT events in ICD carriers.² However, its long-term use is limited by non-cardiac adverse effects that necessitate withdrawal. Dronedarone has a better safety profile, 1 but its efficacy has not been proven in humans for treating VT. Animal trials have shown even higher efficacy in VT than that of amiodarone. In humans, only isolated case reports suggest that it is likely to be effective in this setting,⁴ but no experience has been reported in combination with mexiletine. Our case suggests very high mid-term efficacy of this combination in a patient refractory to all possible therapies excepting heart transplantation, the only option for him before administration of dronedarone plus mexiletine. These drugs dramatically reduced his VT burden, and

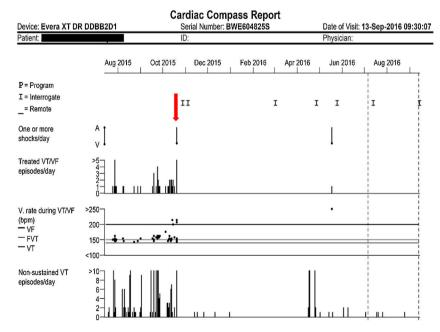

Figure 1 Graphical view of treated ventricular tachycardia/ventricular fibrillation episodes/day (top) and non-sustained ventricular tachycardia episodes/day (bottom). The y-axis represents the number of episodes and the x-axis represents time in months. The vertical downward red arrow indicates the visit when dronedarone was started, in mid-October 2015.

we were able to remove him from the transplantation waiting list. The sparse but striking evidence of their efficacy in our patient suggests the need for human trials to confirm our finding and to lead to their on-label use.

Conflicts of interest

The authors have no conflicts of interest to declare.

References

 Singh BN, Connolly SJ, Crijns HJGM, et al., for the EURIDIS and ADONIS Investigators. N Engl J Med. 2007;357:987–99.

- 2. Gao D, Van Herendael H, Alshengeiti L, et al. Mexiletine as an adjunctive therapy to amiodarone reduces the frequency of ventricular tachyarrhythmia events in patients with an implantable defibrillator. J Cardiovasc Pharmacol. 2013;62:199–204.
- 3. Finance O, Manning A, Chatelain P. Effects of a new amiodarone-like agent, SR 33589, in comparison to amiodarone, D,L-sotalol, and lignocaine, on ischemia-induced ventricular arrhythmias in anesthetized pigs. J Cardiovasc Pharmacol. 1995;26:570–6.
- 4. Fink A, Duray GZ, Hohnloser SH. A patient with recurrent atrial fibrillation and monomorphic ventricular tachycardia treated successfully with dronedarone. Europace. 2010;13:284–5.